

# Journal Homepage: - www.journalijar.com INTERNATIONAL JOURNAL OF

# ADVANCED RESEARCH (IJAR)



Article DOI: 10.21474/IJAR01/xxx DOI URL: http://dx.doi.org/10.21474/IJAR01/xxx

#### **RESEARCH ARTICLE**4108

## TIBIAL HEMIMELIA; DO WE NEED A MODIFICATION OF THE CURRENTLY USED CLASSIFICATION SYSTEMS?

# \*Abdelaal. Ahmed Hamed Kassem<sup>1</sup>, Morsy. Ahmad Fawaz. MD<sup>2</sup>, Ashraf Rashad Marzouk. MD<sup>3</sup> and Ahmed Sleem. MD<sup>3</sup>.

- 1. Assistant lecturer of Pediatric Orthopedic Surgery, Faculty of Medicine, Sohag University, Egypt.
- 2. Lecturer of Pediatric Orthopedic Surgery, Faculty of Medicine, Sohag University, Egypt.
- 3. Lecturer of Orthopedic Surgery, Faculty of Medicine, Sohag University, Egypt.

### Manuscript Info

#### M ----- ---- 11:-4 ----

## Manuscript History

Received: 05 March 2017 Final Accepted: 07 April 2017 Published: May 2017

#### Key words:-

Tibial hemimelia, Tibiofibular, Diastasis

#### Abstract

**Background**: Tibial hemimelia is a rare congenital anomaly, it may occur in isolated form or combined with other congenital anomalies. Different classification systems had been used for classification. While inferior tibiofibular joint diastasis is a well-known accompanying deformity in subtypes of different classification systems; complete diastasis of tibia and fibula is not included in either of classification systems.

**Methods**: Case 1: A 15 days infant presented to our unit with complete diastasis of tibia and fibula from the level of the knee joint. Each bone has its own skin envelop.

Case 2: A four weeks old boy with a partial distal diastasis of tibia and fibula from the level of mid leg downward, with almost completely separate skin envelop for each part of the bone.

A search in the English literature about reported cases with complete diastasis of tibia and fibula and different classification systems for tibial hemimelia was done.

**Result:** No reported cases in the literature with complete diastasis of tibia and fibula.

**Conclusion:** We suggest modification of the current classification systems for tibial hemimelia to include complete diastasis of tibia and fibula as a variant.

Level of evidence: Level IV

Copy Right, IJAR, 2017,. All rights reserved.

#### Introduction:-

Congenital longitudinal deficiency of the tibia is very rare disease with an incidence of 1 in 1,000,000 live births. <sup>i</sup> It was first named Tibial hemimelia by Billroth in 1861. Tibial hemimelia is characterized by partial or complete absence of the bone. It usually occurs as a solitary anomaly but may be part of a complex syndrome. V

Different classification systems had been used for classification of tibial hemimelia. Jones, Barnes and Lloyd-Roberts<sup>vi</sup> in 1978 described a four types classification system for tibial hemimelia, in which the tibia may be totally absent, distal part is absent, proximal part is absent or distal part is absent with distal tibiofibular diastasis as type I, II, III or IV respectively. Kalamchi and Dawe<sup>vii</sup> in 1985 classified tibial hemimelia into three groups: totally absent,

### Corresponding Author: - Abdelaal. Ahmed Hamed Kassem.

Address:- MSc. Assistant lecturer of Pediatric Orthopedic Surgery, Faculty of Medicine, Sohag University, Egypt.

partially absent, or dysplastic with diastasis of the distal tibiofibular joint. In 2008, Weber<sup>viii</sup>believed that these earlier classifications were no longer useful for present-day requirements and suggested a new classification reflecting the severity of the morphology of the condition, clinical prognosis and the importance of any cartilaginous anlage.

In either of the former classification systems, diastasis of the inferior tibiofibular joint appears to be related to different types of tibial hemimelia. However, congenital isolated Congenital diastasis of the inferior tibiofibular joint also presents as a clinical problem such as talipes equinovarus, ankle diastasis, and leg-length inequality as many surgeons agree, despite the exact etiology is not well defined.

We report two cases of tibial hemimelia with complete diastasis of the tibia and fibula with separate skin envelop for each bone, the first case has complete diastasis, while the second case has partial diastasis, where the deformity could not be classified by any of the above systems and hadn't been reported before.

#### Case Report:-

Case 1:

A fifteen days old boy was presented to our pediatric orthopedic surgery unit with a deformed and bifid left leg. His parents were apparently healthy and non-consanguineous and his only brother was normal. His prenatal history was irrelevant. The baby looks generally well. The left knee was sublaxed with complete diastasis of tibia and fibula from the level of knee joint downward, with almost completely separate skin envelop for each bone, the fibula attain a flexed abducted position, while the tibia attain a flexion adduction position. Foot was articulated via dislocated joint with the fibula, while the tibia has no articulation with foot and widely separated from the fibula. Foot is supinated 180 degree with deficient first ray and the foot was smaller than the right side but most of the bones of the foot were present. The dorsalis pedis and tibialis posterior pulses were absent, but strikingly, the foot seems to elicit normal reflexes. There was partial active plantar flexion of the toes but no dorsiflexion. There was some movement in the subtalar or midfoot joints and passive pronation of the foot was possible. Patella could be palpated, a web is presented between the both bones of the leg. No hip subluxation or dislocation could be detected using the screening Barlow and Ortolani tests. Examination of the upper limbs and spine showed no abnormality, Routine abdominal and chest examination by a pediatrician was done and revealed no abnormality. Hip ultrasonographic examination was performed and showed no dislocation or subluxation in either hip joint. Abdominal ultrasonography as well as chest echocardiography was done and revealed no abnormality. Clinical appearance of the limb is shown in Fig.1. Radiographs and computed axial tomography showed a proximally displaced fibula with diastasis of both the proximal and distal tibiofibular joints, widely separated tibia and fibula, ankle joint is not present, deficient medial ray of the foot and medial femoral condyle hypoplasia. (Fig.2).

Case 2: A four weeks old boy with a deformed right leg. There was a distal diastasis of tibia and fibula from the level of mid leg downward, with almost completely separate skin envelop for each part of the bone, the fibula attain a slightly flexed abducted position, articulating with the smaller sized inverted foot. Foot was articulated through a hyperflexible joint with the rudimentary fibula, while the tibia has no articulation with foot and widely separated from the fibula. No other apparent congenital anomalies (Fig. 3).

Treatment possibilities include amputation of the tibial stump with tibialization of fibula. However disarticulation knee with prosthesis replacement is not a far possibility. But we still wait a suitable time for either option. Lack of literature guidelines to treat such case makes the decision making a real clinical dilemma.

#### Discussion:-

Different classification systems for tibial hemimelia is present Although there is no many articles published about the gene location for tibial hemimelia. Distal tibiofibular diastasis is a component of subtype in more than one of these classification systems. But as our case has complete diastasis, not only distal, and separate soft-tissue envelop for both tibia and fibula, our case does not fulfill the criteria of any recognized classification system. However, up to date no classification system entails the complete diastasis of tibia and fibula as a variant. Jones type 4, in which there is distal tibiofibular diastasis and foot is usually positioned between the divergent tibia and the fibula seems to be a possible classification. Our opinion to add these cases description to Kalamchi and Dawe classification as Type IV, As they mentioned different degrees of tibiofibular diastasis within the same soft tissue covering in type III.

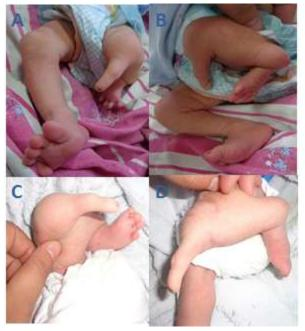

Figure.1 clinical photos of case 1 show complete diastasis of tibia and fibula

Fig. 1:- Clinical photo of the affected limb.

**A:** anterior view showing both limbs, maximally supinated foot.

**B:** side view shows the disrupted ankle and shorter tibial part.

C: oblique view shows foot supination deficient medial ray.

**D:** side view shows the web between both bones.

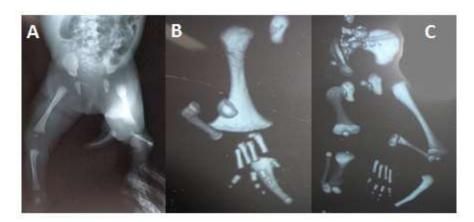

Figure.2
Raiogram and CT scan of case1 shows complete diastasis of tibia and fibula

**Fig. 2:-** Clinical photo of the affected limb.

A: X-ray film, anteroposterior view, showing both lower limbs with complete diastasis of left tibia and fibula.

**B:** CT film shows left femur, disrupted knee tibia and fibula are widely separated.

**C:** CT film shows both lower limbs for comparison.

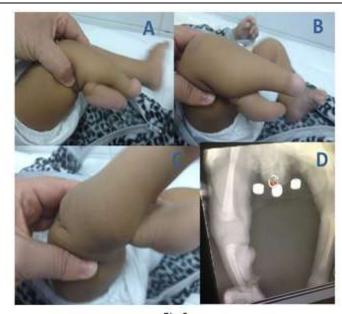

Fig.3
Clinical and radiographic photos of case 2 show partial diastasis of tibia and fibula

#### **References:-**

- 1. Brown FW. The brown operation for total hemimeliatibia.In: Aitken GT (ed) Selected lower-limb anomalies. National Academy of Sciences, 1971; Washington pp 20–28.
- 2. Weber M, Schro"der S, Berdel P, Niethard FU. Register zurbundesweitenErfassungangeborenerGliedmaßenfehlbildungen. Z Orthop.2005; 143:1–5.
- Billroth T. UebereinigedurchKnochendefectebedingteKru
   "mmungen des Fusses. Arch Klin Chir.1861; 1:252–268
- 4. Dankmeijer J. Congenital absence of the tibia. Anat Rec. 1935;62:179–194
- 5. F. Mirzatolooe. Tibialhemimelia with separate soft-tissue cover of the tibia and fibula, J Bone Joint Surg Br. 2011 Jul;93(7):990-1000.
- 6. Jones D, Barnes J, Lloyd-Roberts GC. Congenital aplasia and dysplasia of the tibia with intact fibula: classification and management. J Bone Joint Surg [Br] 1978;60-B:31-9.
- 7. Kalamchi A, Dawe RV.Congenital deficiency of the tibia. J Bone Joint Surg Br. 1985;67(4):581-4.
- 8. Weber M. New classification and score for tibialhemimelia. J Child Orthop. 2008; 2:169–75.
- 9. Bose K. Congenital diastasis of the inferior tibiofibular joint. J Bone JointSurg [Am], 1976;58:886–887.
- 10. Fernandez-Palazzi F, Bendahan J, Rivas S. Congenital deficiency of thetibia: A report on 22 cases. J PediatrOrthop.1998;7:298–302.
- 11. Tuli SM, Varma BP. Congenital diastasis of the tibio-fibular mortise. JBone Joint Surg [Br].1972;54:346–350.
- 12. Kantaputra PN, Chalidapong P. Are triphalangeal thumb-polysyndactyly syndrome (TPTPS) and tibialhemimelia-polysyndactyly-triphalangeal thumb syndrome (THPTTS) identical? : a father with TPTPS and his daughter with THPTTS in a Thai family. Am J Med Genet.2000;93:126–31.
- 13. Stevens CA, Moore CA. Tibialhemimelia in Langer-Giedion syndrome: possible gene location for tibialhemimelia at 8q. Am J Med Genet.1999; 85:409–12.