

# Journal Homepage: - <u>www.journalijar.com</u> INTERNATIONAL JOURNAL OF

# ADVANCED RESEARCH (IJAR)

Article DOI: 10.21474/IJAR01/2820 DOI URL: http://dx.doi.org/10.21474/IJAR01/2820



# RESEARCH ARTICLE

#### TRAUMATIC APPENDICITIS: A CASE REPORT.

Kholoud Abdullah Alharbi, Bayan Abdulrahman Aldeibani, Nada Hamed AlSafari, Ali Saeed Baselem, Bodour Saleh Alsalmi, Firas Fadhel abdeen, Eyad Jamaladdin Saitfattani, Esraa Abbas Bokhari, Shatha Matar Alsaedi, Anoud Abdulrazzaq Althagafi, Alhanouf Hassan Hatim, Eman Meshal Alotibi.Linah Zuhair Zamzami, Eman Kamel Alzayer and Lama Abdulaleem Moaber.

# Manuscript Info

Manuscript History

Received: 15 November 2016 Final Accepted: 17 December 2016

Published: January 2017

Key words:-

Appendicitis Abdominal trauma.

#### Abstract

Appendicitis and trauma may exist together, which causes an interesting debate whether trauma has led to appendicitis. We report a case of appendicitis after an abdominal trauma. Our patient developed acute appendicitis following a stab wound in the right iliac fossa. Surgical exploration confirmed the traumatic origin of appendicitis, appendectomy was performed and our patient made an excellent recovery. In non operative management of abdominal trauma, physical examinations and radiological explorations should be repeated in order to diagnose traumatic appendicitis.

......

Copy Right, IJAR, 2016,. All rights reserved.

# Introduction:-

Trauma and appendicitis are the commonest emergency conditions requiring surgery, especially in young adults. The pathological process in appendicitis generally starts with obstruction of the appendiceal lumen and may progress to peritonitis and development of intraabdominal abscess via appendiceal inflammation and perforation. An abdominal trauma may be responsible for damage of digestive tract or solid organs (liver or spleen). Occasionally, appendicitis and trauma exist together, which causes an interesting debate whether trauma has led to appendicitis. Actually, the role of abdominal trauma is still uncertain in the etiology of appendicitis. Blunt abdominal trauma or penetrating trauma like a stab wound may lead to an acute inflammatory response which is suggested to be the probable mechanism of traumatic appendicitis.

We report a case of appendicitis after an abdominal trauma (stab wound). To our knowledge, it is the first case of acute appendicitis after a stab wound reported in the literature.

# Case report:-

A 24 year-old man was admitted to the emergency department because of an abdominal injury following a stab wound which occurred on the same day. He said he was assaulted one hour before his admission by a stab wound in the right iliac fossa. His assailant used a sharp instrument (kitchen knife). The physical examination showed a conscious patient hemodynamically stable whose temperature was 37°C, whose pulse rate was 80 beats/min, whose respiratory rate of 20 breaths/min and whose blood pressure was 130/80 mmHg. Abdominal examination was normal out of mild tenderness at the abdominal wound which was located in the right iliac fossa. Laboratory investigations showed that the hemoglobin level was 12.8 g/dl, and the white blood cell count was 9800/mm3. Abdominal ultra sonography (US) was normal. So, a non operative management was decided. The penetrating abdominal wound (2 centimeters in length) was located in the right iliac fossa. It was disinfected and sutured. The

day after his hospitalization, he had acute right iliac fossa pain. On examination, he was found to have a blood pressure of 120/80 mmHg, a pulse rate of 80 beats/min and a respiratory rate of 20 breaths/min; he was mildly pyrexial at 37.5°C. Abdominal examination revealed tenderness in the right iliac fossa. Laboratory investigations showed that the hemoglobin level was stable, but the white blood cell count was significant for a leukocyte count of 14,000/mm3 with 80% polymorphonuclear leukocytes. Then, abdominal US showed acute appendicitis (Figure 1). An emergency operation was performed. At laparotomy, a right paracolic retroperitoneal hematoma was detected. The patient had pelvic appendix in position. The appendix was hyperemic and edematous. Hematomas of the caecal wall and of the appendiceal wall were found (Figure 2). Appendectomy was performed. Histopathology confirmed diagnosis of acute appendicitis. Our patient made an excellent recovery, and he was discharged from the hospital in stable condition 2 days later.

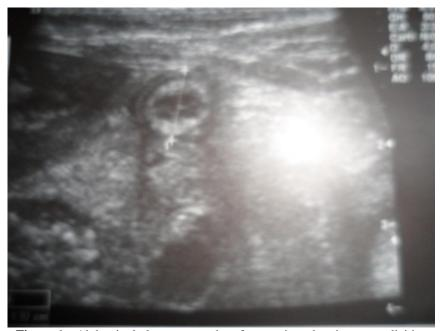

**Figure 1:-** Abdominal ultra sonography of our patient showing appendicitis.

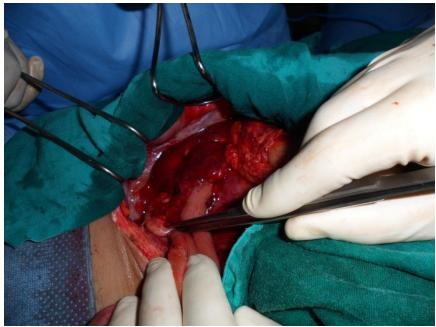

Figure 2:- Intra operative photo showing the right para colic retroperitoneal hematoma and the appendicitis.

This study was performed according to the declaration of Helsinki and approved by the Local Ethical Committee.

#### **Discussion:-**

The acute appendicitis is the most common abdominal surgical emergency. It is an acute inflammation of the appendix related mostly with obstruction of the appendiceal lumen. This obstruction is usually caused by an inspissated stool, a mucus plug, or a foreign body [1]. Non-obstructive causes are also discussed such as bacterial invasion of the lymphoid tissue of the appendix [2]. Abdominal trauma was also mentioned as a possible etiologic factor in acute appendicitis. Interest in the association between appendicitis and blunt abdominal trauma may have begun with illusionist Harry Houdini's untimely death in 1926; he is said to have died from a rupture appendix after a blow to the abdomen. During the 1930s, reports of blunt abdominal trauma and subsequent appendicitis began to appear [3] (Table 1). However, only few cases of minor BAT and TA have been reported in the literature, which may be attributed to the rarity or the difficulty to diagnose this relationship. Hennington and al. reported two cases of blunt abdominal trauma producing acute appendicitis. In both cases, blunt abdominal trauma has produced appendiceal edema with inflammation and hyperplasia of appendix lymphoid tissue, and then, obstruction of the appendiceal lumen, leading to acute appendicitis [4]. Ciftçi and al reported 5 cases of appendicitis occurring after abdominal trauma suggesting the same mechanism [2]. It is well known that intra-abdominal pressure increases in varying degrees in every blunt abdominal trauma case [5, 6, 7]. According to Ramsook [3], a sudden increase in intra abdominal pressure may lead to an increased intra ceacal pressure followed by a rapid distention of the appendix which may result in appendicitis.

**Table 1:-** Review of the cases of traumatic appendicitis reported in the literature

Authors		Mechanism of traumatism
Richard J. Behan, Ann Surg. 1927 Feb	14 cases	Bicycle Fall, Industrial accident
85(2):263–8.		
G.K. Rhodes, California and western	7 cases	Abdominal trauma during scuffle,
medicine, vol 53 n°4		sports injury, industrial accident, car
		crash
Hennington and al. Annales of surgery,	2 cases	Industrial accident, Bicycle fall
1991		•
B. Etensel and al. Emerg Med J 2005	5 cases	4 car crashes, 1 fall from a height of
22:874–877		10 meters
A.O. C iftçi, and al.Eur J Pediatr	5 cases	Abdominal trauma
Surg1996;6:350–3.		
Hager and al., Emerg Med J 2002 19:366-	1 case	Fall from a ladder
367		
L. Pisoni and al. Ann Ital Chir. 2006 Sep	1 case	Abdominal trauma
Oct 77(5):441-2		
Atalla MA and al.ANZ J Surg. 2010 Jul-	1 case	Car Crash
Aug 80(7–8):572-3		
Paschos KA and al., Emerg Med Australas.	1 case	Blunt abdominal trauma
2012 Jun 24(3):343–6.		
Wani I. Post traumatic retrocecal	8 cases	Fall, Kicked in the abdomen, Bicycle
appendicitis. OA Case reports 2013 May		fall
01; 2 (4): 31		
	Richard J. Behan, Ann Surg. 1927 Feb 85(2):263–8.  G.K. Rhodes, California and western medicine, vol 53 n°4  Hennington and al. Annales of surgery, 1991  B. Etensel and al. Emerg Med J 2005 22:874–877  A.O. C iftçi, and al.Eur J Pediatr Surg1996;6:350–3.  Hager and al., Emerg Med J 2002 19:366–367  L. Pisoni and al. Ann Ital Chir. 2006 Sep Oct 77(5):441-2  Atalla MA and al.ANZ J Surg. 2010 Jul-Aug 80(7–8):572-3  Paschos KA and al., Emerg Med Australas. 2012 Jun 24(3):343–6.  Wani I. Post traumatic retrocecal appendicitis. OA Case reports 2013 May	Richard J. Behan, Ann Surg. 1927 Feb 85(2):263–8.  G.K. Rhodes, California and western medicine, vol 53 n°4  Hennington and al. Annales of surgery, 1991  B. Etensel and al. Emerg Med J 2005 5 cases 22:874–877  A.O. C iftçi, and al.Eur J Pediatr 5 cases Surg1996;6:350–3.  Hager and al., Emerg Med J 2002 19:366– 1 case 367  L. Pisoni and al. Ann Ital Chir. 2006 Sep Oct 77(5):441-2  Atalla MA and al.ANZ J Surg. 2010 Jul- 1 case Aug 80(7–8):572-3  Paschos KA and al., Emerg Med Australas. 2012 Jun 24(3):343–6.  Wani I. Post traumatic retrocecal appendicitis. OA Case reports 2013 May

Serour and all have claimed that direct appendiceal injury is generally coexistent with other intra-abdominal organ injuries, and that the appendix is very rarely affected by direct trauma as it is very mobile and its dimensions very small [8]. As for our patient, hypothesis of appendicitis and abdominal trauma both existing together was easily dismissed because he was attacked by a sharp instrument. The stab wound in the right iliac fossa produced a penetrating abdominal wound. Then, the sharp instrument traumatized the meso colon and the meso appendix, causing the para colic retroperitoneal hematoma and hematomas of the caecal wall and the appendiceal wall. The result of these anatomic lesions was acute appendicitis due to the consequent luminal obstruction of the appendix.

#### Conclusion:-

Appendicitis may follow abdominal trauma. Blunt abdominal trauma leading to appendicitis is rare, and occasionally, appendicitis and trauma exist together, which causes an interesting debate whether trauma has led to appendicitis. We report a case of abdominal trauma due to a sharp instrument which directly led to acute appendicitis. As the abdominal trauma was not a BAT, it was easy to relate the stab wound in the right iliac fossa to acute appendicitis. In non operative management of abdominal trauma, physical examinations, abdominal ultra sonography and/or abdominal computed tomography should be repeated for diagnosis of traumatic appendicitis in order to prevent potential complications of appendicitis.

#### Consent:-

Written informed consent was obtained from the patient for publication of this case report and any accompanying images.

Authors' information

King Faisal Hospital, General Surgery Department.

**Declarations** 

# Authors' original submitted files for images

Below are the links to the authors' original submitted files for images. 13017\_2013\_308\_MOESM1\_ESM.jpeg Authors' original file for figure 1 13017\_2013\_308\_MOESM2\_ESM.jpeg Authors' original file for figure 2

#### **Competing interests**

All authors declare no competing interests.

**Authors' contributions** 

none.

# References:-

- Etensel B, Yazici M, Gursoy H, Ozkisacik S, Erkus M: The effect of blunt abdominal trauma on appendix vermiformis. Emerg Med J. 2005, 22: 874-877. 10.1136/emj.2004.018895.PubMed CentralView ArticlePubMedGoogle Scholar
- 2. Ciftçi AO, Tanyel FC, Buyukpamukçu N: Appendicitis after blunt abdominal trauma: cause or coincidence?. Eur J Pediatr Surg. 1996, 6: 350-353. 10.1055/s-2008-1071013. View Article Pub Med Google Scholar
- 3. Ramsook C: Traumatic appendicitis: fact or fiction?. Pediatr Emerg Care. 2001, 17: 264-266. 10.1097/00006565-200108000-00011.View ArticlePubMedGoogle Scholar
- 4. Hennington MH, Tinsley JR EA, Proctor HJ: Acute appendicitis following blunt abdominal trauma. Ann Surg. 1991, 214: 61-63.**PubMed CentralView ArticlePubMedGoogle Scholar**
- Schein M, Klipfel A: Local peritoneal responses in peritonities-clinical scenarios i: peritoneal compartment responses and its clinical consequences. Sepsis. 1999, 3: 327-334. 10.1023/A:1009861629215. View ArticleGoogle Scholar
- 6. Km S, Pm B, Miller JS: Abdominal compartment syndrome after mesenteric revascularization. J Vasc Surg. 2001, 34: 559-561. 10.1067/mva.2001.117150. View ArticleGoogle Scholar
- 7. Saggi B, Sugerman H, Ivatury R: Abdominal compartment syndrome. J Trauma. 1998, 45: 597-609. 10.1097/00005373-199809000-00033. View ArticlePubMedGoogle Scholar
- 8. Serour F, Efrati Y, Klin B: Acute appendicitis following abdominal trauma. Arch Surg. 1996, 131: 785-786. 10.1001/archsurg.1996.01430190107026. View ArticlePubMedGoogle Scholar.