

Journal Homepage: -www.journalijar.com

INTERNATIONAL JOURNAL OF ADVANCED RESEARCH (IJAR)



Article DOI:10.21474/IJAR01/16852 **DOI URL:** http://dx.doi.org/10.21474/IJAR01/16852

RESEARCH ARTICLE

CONNOTATION OF MICRONUCLEUS AS A BIOMARKER IN CERVICAL INTRAEPITHELIAL LESIONS AND CARCINOMA

Priyadarshini Devendrappa, Jyothi Anantharaj, Jha Sangita Ravindra, Sharvika Dubey and Jayashree H.K

Manuscript Info

Manuscript History

Received: 05 March 2023 Final Accepted: 09 April 2023 Published: May 2023

Key words:-

Exfoliative, Micronuclei, Biomarker, Carcinoma

Abstract

Introduction: The Pap smears study is the most rampant and cost-effective method for cervical cancer screening. The role of micronuclei in exfoliated cells of pap smears is the greater beneficial tool used in the screening of cervical cancers. They are intracytoplasmic inclusions made up of chromatin fragments that suggest instability in the chromosomes and they are found in great numbers in carcinogen-exposed tissues long before any clinical signs occur.

.....

Aims: To evaluate the predominance of Micronuclei as a biomarker in various premalignant and malignant lesions of cervixand to explore the association between various grades of cervical lesions and micronuclei frequency.

Materials &Methods: A prospective study was done in the cytopathology section on 250 cervical pap smears collected in the Pathology laboratoryRajarajeswari medical college, Bangalore. The study period was from January 2021 to June 2021. Slides containing the cell material were stained with Papanicolaou stain, The results were analyzed as per the Micronuclei Scoring done per 1000 exfoliated squamous cells under light microscopy

Results: In this study of 250 cervical pap smear screening, there was a stepwise gradual increase in micronuclei count(MN score)from Inflammatory lesions to carcinoma cervix. Inflammatory 2.04 ± 0.43 , Atypicalsquamous cells of undetermined significance 3.9 ± 1.73 , Atypical squamous cells - High grade5.64 ± 1.83 ,Low grade squamous intraepithelial lesion 7.68 ± 1.48 , High grade squamous intraepithelial lesion08 12.32 ± 2.68 and Intraepithelial Carcinoma 18.60 ± 2.83 . **Conclusion:** MN scoring on cervix squamous epithelial cells is a simple and reliable objective test that may be performed on routine Pap-stained smears and can be used as adjunctive to the screening of cervical cancers and provide a potential pathway for disease monitoring in the future.

Copy Right, IJAR, 2023,. All rights reserved.

Introduction:-

Cancer cervix is a primary cause of morbidity and mortality among women globally, with more than half a million new cases diagnosed each year. It is therefore a considerable public health issue. The second most prevalent cancer in women is cervix cancer and the most familiar cancer in several developing nations[1].

Since cervical cancer develops from precursor lesions over time and loses aberrant cells, cytology screening is beneficial in preventing it. Dysplasia of the epithelial or surface lining of the cervix is the first microscopic change associated with CIN.

The Papanicolaou (Pap) test is a well-established procedure for determining the dysplastic cells obtained from preneoplastic differentiation of the cervix[2,3].

Another test that has been successfully utilized to screen population groups at risk for malignancies of the oral cavity, urinary bladder, cervix, and oesophagus is the micronucleus (MN) test on exfoliated cells.

Micronuclei are the extra-nuclear remnants formed during the cell division process because of damaged chromosomal fragments that are not integrated into the cell nuclei. The existence of MN indicates genomic instability due to chromosomal aberration and represents cancer risk. In most cancers, the number of micronuclei increases over a while[4].

The target of this study is to look at the prevalence of micronuclei in exfoliated cells of cervix mucosa to see if there is an association between the presence of micronuclei and high-grade cervical lesions and cervical cancer.

MN assay is a fast, safe and a reliable technique to assess genomic instability and does not require too much expensive equipment, this test could be incorporated into routine Pap test an additional criterion for the early detection of genomic instability.[5].

The objective of this study is to analyze the importance of micronuclei in exfoliated cells of cervical pap smears and to explore the association between various grades of cervical lesions and micronuclei frequency. To evaluate the predominance of Micronuclei as a biomarker in various premalignant and malignant lesions of cervix.

MN score may be helpful in identifying the true CIN cases that are mislabelled as ASCUS on cervical smear. In future, MN score can be used as an additional biomarker in cervical cancer screening[6].

Materials & Methods:-

Source of Data:

This was a 6-month prospective study of the MN score in the entire spectrum of cervical lesions which was performed in the Department of Pathology, Rajarajeswari medical college, and hospital (January 2021 to June 2021).IEC NO: RRMCH-IEC/51/2021

A total of 250 cases were included in this investigation, with normal (52), Inflammatory (158) and Atypical squamous cells of undetermined significance (ASCUS) cases were 18

Atypical squamous cells – High grade(ASC-H) -09 cases and Low grade squamous intraepithelial lesion (LSIL) were 03 in the study

There were 8 cases of High grade squamous intraepithelial lesion (HSIL) 08 and Intraepithelial Carcinoma (IC)were only 02 cases.

Inclusion Criteria:

- 1. The study included all cervical pap smears with adequate cellularity.
- 2. The study included only cells with the presence of complete nuclei that are not clumped, smeared, or overlapped.

Exclusion Criteria:

- 1. Reporting on insufficient samples.
- 2. Counting and scoring was not done on degenerated cells, cells obscured by blood, debris, mucus, inflammatory cells and bacteria

Methodology:-

Exfoliated cervical cells were collected with the sterile cytobrush and Ayre's spatula by gynecologists after obtaining consent from patients that these samples will be examined for study purposes.

Smears were prepared from each sample on a glass slide, which was fixed in 95% alcohol for 10-15 minutes and stained with conventional Papanicolaou stain in the department of cytology.

A prospective study was conducted from January 2021 to June 2021 in the department of pathology on 250 cervical PAP smears which were classified according to Bethesda 2015 guidelines for reporting cervical cytology. [7]

Criteria for Micronuclei:

- The diameter of MN was variable from 1/16 to 1/3 the diameter of the main nucleus.
- The shape, color, and texture of MN were the same as those of the nucleus.
- Staining intensity was similar to, or slightly weaker than that of the nucleus.
- Round to oval in shape having proximity but no actual contact with the nucleus.
- The plane of focus was the same as that of the main nucleus.
- Cells lying singly were preferred.

MN scoring:Counting of micronuclei per 1000 epithelial cells under oil immersion(x100). The zigzag method was followed for screening the slides using Tolbert et.al criteria of micronuclei scoring [8].

The significance of variance between the mean MN scores of the diagnostic groups was analyzed by one-way analysis of variance (ANOVA). The least significant difference/least square deviation test was used to calculate the P value.

Results:-

Out of the 250 cases, the majority, 158(63%) cases were inflammatory while 52 (21%) cases were of NILM, 18 (7%) cases were of ASCUS, 09 (4%) cases were ASCH, 03 (1%) cases were LSIL, 8 (3%) cases were HSIL, and 02 (1%) cases were of invasive carcinoma (IC). The inflammatory lesions and Negative intraepithelial lesions were included under non-neoplastic cervical lesions. LSIL, HSIL, and IC lesions were covered under neoplastic lesions and ASCUS cases were categorized separately.

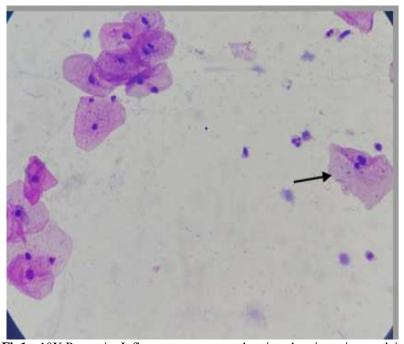

Fig1:- 10X Pap stain: Inflammatory smears showing showing micronuclei.

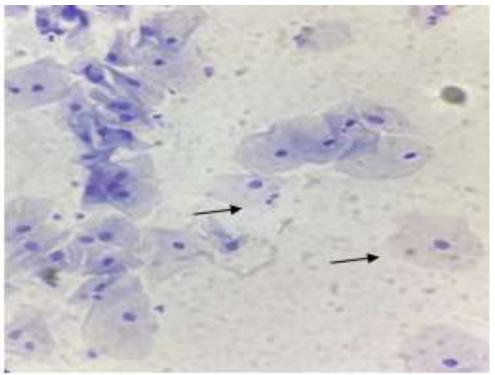

Fig 2:- 10X Pap stain: ASCUS smear showing micronuclei.

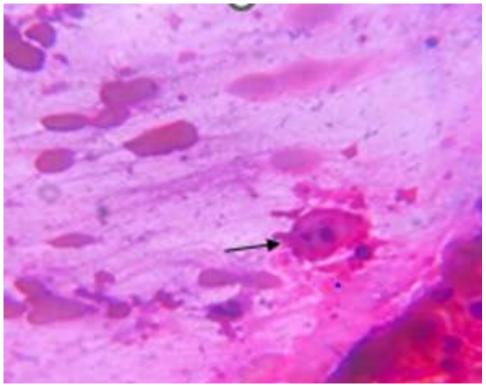

Fig 3:- 10X Pap stain: ASC-H smear showing micronuclei.

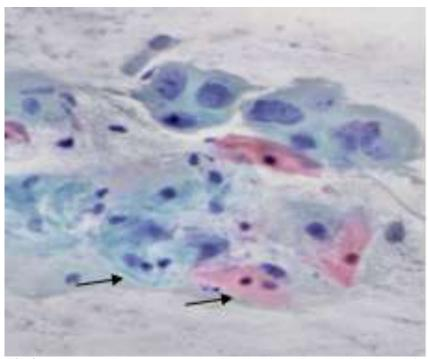

Fig 4:- 10X Pap stain: LSILsmear showing showing micronucleimicronuclei.

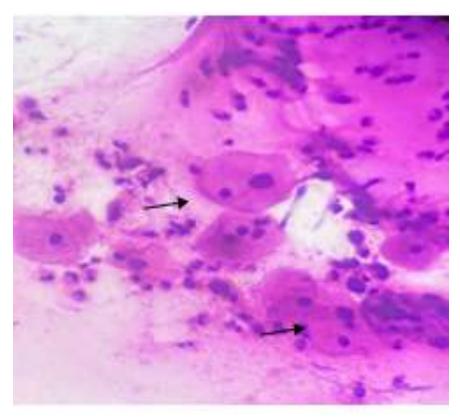

Fig 5:- 10X Pap stain:HSIL smear showing micronuclei.

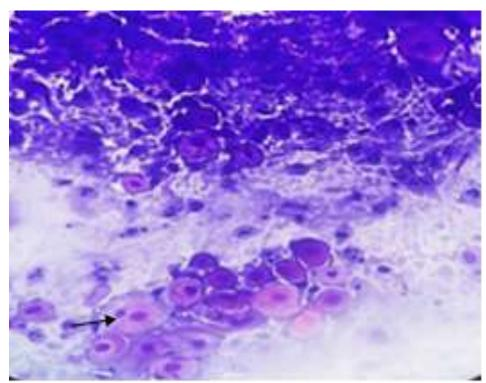

Fig 6:- 10X Pap stain: Intraepithelial Carcinomamicronuclei.

Table 1:- Mean age distribution of the patients.

Groups	Number of cases	Age Range in Years	Mean Age in Years
Normal	52	28-37	32.50
Inflammatory	158	27-38	32.50
ASCUS	18	28-60	44.00
ASCH	09	28-64	46.00
LSIL	03	33-55	44.00
HSIL	08	37-53	45.00
IC	02	34-56	45.00
TOTAL	250		

Atypical squamous cells of undetermined significance (ASCUS), Atypical squamous cells – High grade (ASC-H), Low grade squamous intraepithelial lesion (LSIL), High grade squamous intraepithelial lesion (HSIL) and Intraepithelial Carcinoma (IC).

The mean age was more in ACSH, HISL, and IC groups compared to NILM and inflammatory groups.

Table 2:- Micronuclei score in various cervical pap smear lesions.

Groups	MN Score	Mean sum of	P Value
		squares	
Normal	1.80 ± 0.58		
Inflammatory	2.04 ± 0.43		
Atypical squamous cells of undetermined significance	3.9 ± 1.73		
(ASCUS)			
Atypical squamous cells – High grade (ASC-H)	5.64 ± 1.83		
Low grade squamous intraepithelial lesion (LSIL)	7.68 ± 1.48		
High grade squamous intraepithelial lesion (HSIL)	12.32 ± 2.68		
Intraepithelial Carcinoma (IC)	18.60 ± 2.83	293.983	< 0.0001

The mean MN scores \pm SD in NILM, inflammatory, ASC-US, ASCH, LSIL, HSIL, and SCC cases were 1.80 ± 0.58 , 2.04 ± 0.43 , 3.9 ± 1.73 , 5.64 ± 1.83 , 7.68 ± 1.48 , 12.32 ± 2.68 , and 18.60 ± 2.83 respectively.

Micronucleus in various lesions is depicted in the images shows a stepwise gradual increase in MN score from inflammatory to ASC-US to LSIL to HSIL group, followed by a slight increase in IC. The result was statically significant with p value <0.0001

Table 3:- Biopsy outcome.

Groups	Number of cases	Biopsy Outcome	
Normal	52	Biopsy was not done	
Inflammatory	158	Biopsy was not done	
Atypical squamous cells of undetermined	18	15 cases- Chronic cervicitis with	
significance (ASCUS)		koilocytosisand	
		3 cases- CIN I	
Atypical squamous cells - High grade	09	2 cases - Chronic cervicitis,	
(ASC-H)		6 cases- CIN I and 1 case - CIN II	
Low grade squamous intraepithelial lesion	03	1 case - CIN I and 2 cases - CIN II	
(LSIL)			
High grade squamous intraepithelial lesion	08	5 cases - CIN II and 3 cases - CIN III	
(HSIL)			
Intraepithelial Carcinoma (IC)	02	2-Squamous cell carcinoma cervix	

CIN- Cervical Intraepithelial Neoplasia

Discussion:-

The test for micronucleus was first proposed in the 1970s by Boller and Schmidt. In 1982 Stich and his colleagues stated the human biomonitoring study by Micronuclei procedure in exfoliated cells of buccal mucosa and other tissues like the oesophagus [9].

The micronuclei scoring is considered an elementary, diligent, modest, feasible, and non-invasive test used for treating patients who are at high carcinogenic risk and vulnerability to genotoxic agents such as tobacco, radiation exposure, and oncogenic virus. The prevalence of micronuclei in clinically normal tissue, in high-risk patients is analogous to a higher risk of carcinogenesis.[10].

Micronucleus is shaped by Chromosomal particles which abort to integrate into the cell during cell division. Micronucleus formation is a precise biomarker for chromosomal destruction and indicated the deterioration of chromosomes [11].

This study included the complete spectrum of cervical lesions, which showed a compelling difference in micronuclei score in High grade squamous intraepithelial lesions and intraepithelial carcinoma when compared to low-grade inflammatory and other The ample discrepancy in the Micronuclei scores among the similar group but different individuals may be likely due to genotoxic agents exposure, variable lifestyle modifications, genetic factors, different ethnic groups, and various other elements related to carcinogenesis and breakdown of chromosomes. These factors recommended that micronuclei formation is not solely involved in carcinogenesis, relatively it is considered a multifactorial phenomenon. The marked increase in micronuclei frequency is further reminiscent of heightened chromosomal damage rather than cancer. However, malignant and premalignant settings show significant micronuclei score. As a result, increased MN is indicative but not diagnostic of pre-neoplastic conditions, and caution should be exercised through careful clinical history and examination [13,14].

The main components that promote the micronuclei formation are metabolic stress by the neoplastic growth, the products released by the tumor which are clastogenic, mitosis dysfunction, anaphase bridges breakdown and a high risk of HPV infection [15].

The micronuclei scoring is a simple, fast, and predictable test done on conventional pap smears cervical epithelial cells and acts as a biomarker in cervical cancer screening and early revelation of genomic instability. The difficulties endured during micronuclei scoring are bacterial colonies, keratohyalin granules, nuclear debris and stain deposits [16,17,18].

	Present study	Kalpana MK et al [30]	Gayathri et al[1]	Samantha et al[2]	Ambrosie et al[6]
NILM	1.80 ±0.58	0.38 ± 0.7	0.84 ±0.6	1.02 ±1.5	1.2 ±1.1
Inflammatory	2.04 ±0.43	1.04 ±1.0	1.06 ±0.8	0.42 ±0.7	2.5 ±1.4
ASCUS	3.9 ±1.73	1.29 ±0.5	3.00 ±0.7	2.87 ±2.22	3.4 ±1.4
L-SIL	7.68 ± 1.48	1.89 ±0.6	4.77 ±1.4	4.73 ±5.6	4.21 ±0.97
H-SIL	12.32 ±2.68	3.73 ±1.9	4.77 ±1.4	21.3 ±17.1	4.86 ±1.21
Intraepithelial Carcinoma (IC)	18.60 ± 2.83	6.67±0.81	10.5±2.01	18.50 ± 9.54	5.78 ± 8.6

Table 4:- Comparison of Micronuclei score in various studies and present study.

Atypical squamous cells of undetermined significance (ASCUS), Atypical squamous cells – High grade (ASC-H), Low grade squamous intraepithelial lesion (LSIL), High grade squamous intraepithelial lesion (HSIL) and Intraepithelial Carcinoma (IC).

The Present study was similar to Kalpana M K et al and Gayathri et al studies showed significant difference with LSIL thannormal (p<0.000), inflammatory (p=0.001), ASC-US (P=0.028), HSIL (p<0.000), and IC (p<0.000), but not with the ASC-H (p=0.64) group.

Samantha et al and Ambrosie et al study stated that MN scores of IC and HSIL were significantly high compared to the normal (p < 0.000). They also found that a gradual increment of MN scores with an upward trend was noted from the NILM to LSIL. A huge leap was evidenced from LSIL to HSIL, as observed in the current study.

Safioz et al. stated that bacterial colonies are discriminated from micronuclei by their peculiar color, shape, and depth of staining. Deposits of stain are seen as polymorphic granules on the cells and are easily distinguished from clearly stained micronuclei in Pap stain [19].

Palaskar et.al has demonstrated that, compared to Giemsa stain, Pap stain is preferable for Micronuclei counting because in the clear cytoplasm, micronuclei are identified conveniently.[20]. Liquid-based cytology smears are better for the micronuclei counting and for special DNA -specific special stains as an access to genomic damage encountered in exfoliated cervical epithelial cells[21].

Micronuclei counting in exfoliated cells with intact boundaries evaluated by various criteria described by Heddle, Stich and Rosin, and Tolbert etal criteria for revealing the micronuclei as follows [22].

In the present study of 250 Cervical Pap smear screening there was a stepwise gradual increase in micronucleus count from inflammatory to Abnormal squamous cells of Undetermined significance to Abnormal squamous cells cannot exclude HSIL to Low grade squamous intraepithelial lesion to High grade squamous intraepithelial lesion and

IC group [23,24].

Therefore, the merger of micronuclei assays and pap smear tests is an adjuvant to increase sensitivity and specificity. Genomic insult plays a pivotal role in the progression of degenerative disorders and cancers MN surveillance could be a screening method in routine pap smear reporting for prior identification of cytogenetic aberrations in the assessment of cancer [25,26].

Limitations of the study may be small sample size and in conventional pap smear study, false positive results are higher due to presence of nuclear debris and stain deposits.

Conclusion:-

The micronuclei scoring is a simple, fast, and predictable test done on conventional pap smears, cervical epithelial cells, and acts as a biomarker in cervical cancer screening and early revelation of genomic instability

This Micronuclei scoring could be incorporated into routine Pap tests as an additional criterion for the early detection of genomic instability since it is fast, safe, and reliable and does not require an expensive equipment.

As a result, combining the MN assay with the regular cervical pap smear reporting will improve the sensitivity and specificity by providing information on genomic aberrations as well as cytological parameter evaluation.

Acknowledgment:-

I would like the Management of Rajarajeswari Medical college for their constant support and guidance.

Conflict Of Interest:

The authors declare no conflict of interest

References:-

- 1. Gayathri B, Kalyani R, Hemalatha A, Vasavi B. Significance of micronucleus in cervical intraepithelial lesions and carcinoma. Journal of cytology. 2012; 29(4): 236–240.
- 2. Samanta S, Dey P, Nijhawan R. Micronucleus in cervical intraepithelial lesions and carcinoma. Acta cytologica. 2011;55(1):42-7.
- 3. Amoolya Bhat, Vijaya C, Padmasri R. Apoptosisand micronucleus in cervical pap smears: promising assays to increase the diagnostic value of the test. Annals of Pathology and Laboratory Medicine. 2016; 03(04):320-328.
- 4. Zehra Safi OZ. micronucleus scoring: An available approach in the evaluation of genomic damage in exfoliative cervicovaginal cells. Annals of cytology and pathology. 2020; 5(1): 064-067.
- 5. Mahanta T, Saha D, Roy P, Agarwal I, Maiti B, Kumar N. does micronucleus score significantly correlate with dysplasia in cervical pap smears? Journal of medical science. 2020; 40(6): 251-256.
- 6. Ambroise MM, Balasundaram K, Phansalkar M. Predictive value of micronucleus count in cervical intraepithelial neoplasia and carcinoma. Turk PatolojiDerg. 2013;29(3):171-8.
- 7. Nayar R, Wilbur C D. The Bethesda system for reporting cervical cytology. 3rd edition. Springer.2015
- 8. Tolbert PE, Shy CM, Allen JW. Micronuclei and other nuclear anomalies in buccal smears: a field test in snuff users. Am J Epidemiol. 1991;134(8):840–50.
- 9. Bueno CT,Dornelles da Silva CM, Barcellos RB, Silva da J, Santos dos S, Menezes Sampaio JE et al. Association between cervical lesion grade and micronucleus frequency in the Papanicolaou test. Genetics and molecular biology. 2014; 37(3); 496–499.
- 10. Jayasabarinathan M, SohinderK, Vijayadevi. Micronucleus assay in urothelial cells is a diagnostic indicator in carcinoma cervix. Journal of evolution of medical and dental science. 2015; 4(30): 5142-5149.
- 11. Solmaz A, Kahraman G. Does the presence of micronuclei in cervicovaginal smears help diagnose cancer early? Nigerian journal of basic and clinical sciences. 2020; 17(1): 17-20.
- 12. RanjiniB, Sharma R, Ramdas A. Significance of micronuclei score as a screening tool in cervical intraepithelial neoplasia and cervical cancer. International journal of scientific research. 2018; 7(5): 21-23.
- 13. Sundararajan SK, Natarajan PS, Kanchana. Micronucleus Assay in Urothelial Cells in Cancer Cervix. Journal of clinical and diagnostic research. 2017; 11(3): XC01-XC03.
- 14. Sheikh S, Popat C, Mona Der. Significance of micronuclei (MN) scoring in various epithelial lesions- special emphasis on breast lesions. International journal of research medicine. 2019; 8(1): 13-16.
- 15. Gursatej G, Baljit K. Elevated frequency of Micronuclei in uterine smears of cervix cancer patients. International journal of cytology, cytosystematics and cytogenetics. 2003; 56(2); 217-222.
- 16. Adam M L, Pini C, Tulio S, Cantalicelinslapenda JC, Torres AR, Correia santos dos MT et al. Assessment of the association between micronuclei and the degree of uterine lesions and viral load in women with human papillomavirus. Cancer genomics & proteomics. 2015; 12(2): 67–71.
- 17. Reis Campos LM, Luz Dias F, Antunes LM, Murta EF. Prevalence of micronuclei in exfoliated uterine cervical cells from patients with risk factors for cervical cancer. Sao Paulo Med J 2008; 126:323-8.
- 18. Gandhi G, Kaur A. The micronucleus test in uterine epithelial cells of cervix cancer patients. J Hum Ecol2003; 14:445.
- Safioz Z, Doğan Gun B, Ozdamar SO. Evaluation of Micronuclei, Nuclear Anomalies, and the Nuclear/Cytoplasmic Ratio of Exfoliated Cervical Epithelial Cells in Genital Candidiasis Acta Cytologica 2015; 59: 180-186
- 20. Palaskar S, Jindal C. Evaluation of micronuclei using Papanicolaou and may Grunwald–Giemsa stain in individuals with different tobacco habits: a comparative study. J Clin Diagn Res. 2011;4:3607–13.
- 21. Singaraju M, Singaraju S, Parwani R, Wanjari S. Cytogenetic biomonitoringin petrol station attendants: A micronucleus study. J Cytol 2012; 29:1-5.

- 22. Samanta S, Dey P, Nijhawan R. Micronucleus in cervical intraepithelial lesions and carcinoma. Acta Cytol 2011; 55:42-7.
- 23. Shashikala R, Indira AP, Manjunath GS, Rao KA, Akshatha BK. Role of micronucleus in oralexfoliative cytology. J Pharm Bioallied Sci 7: 2012: 409-413.
- 24. Sabharwal R, Verma P, Syed MA, Sharma T, Subudhi SK, Mohanty S et al. et al. Emergence of micronuclei as agenomic biomarker. Indian J Med Paediatr Oncol 2015; 36: 212-218
- 25. Kashyap B, Reddy PS. Micronuclei assay of exfoliated oral buccal cells: Means to assess thenuclear abnormalities in different diseases. J Can Res Ther2012: 8:184-191
- 26. Arul P, Smitha S, Masilamani S, Akshatha C. Micronucleus Assay in Exfoliated Buccal Epithelial Cells Using Liquid Based Cytology Preparations in Building Construction Workers. Iran J Pathol2018;13: 30-37.
- 27. Bhat A, Vijaya C, Padmasri R. Apoptosis and Micronucleus in Cervical Pap Smears: Promising Assays to Increase the Diagnostic Value of The Test. Annals of Pathology Laboratory Medicine 2016; 3: 320-328.
- 28. Setayesha T, Kundi M, Nersesyan A, Stopper H, Fenech M, Krupitza G et al. Use of micronucleus assays for the prediction and detection of cervical cancer: a meta- analysis, carcinogenesis.2020;41(10): 1318-1328.
- 29. Maleskic S, Juric N, Mackicdurovic M, Ibrulj S. Significance of micronucleus in cervical smears—pilot study. Int. J. Sci. Res. 2017; 6:1472-4.
- 30. Kalpana Kumari MK, Kavya J. Micronucleus and its significance in spectrum of cervical lesions Archives of Cytology and Histopathology Research, January-March, 2017; 2(1):5-9.