

 <p>ISSN NO. 2320-5407</p>	<p>Journal Homepage: - <a href="http://www.journalijar.com">www.journalijar.com</a></p> <p><b>INTERNATIONAL JOURNAL OF ADVANCED RESEARCH (IJAR)</b></p> <p>Article DOI: 10.21474/IJAR01/20992 DOI URL: <a href="http://dx.doi.org/10.21474/IJAR01/20992">http://dx.doi.org/10.21474/IJAR01/20992</a></p>	
---	--	---

### RESEARCH ARTICLE

## PROGNOSTIC UTILITY OF GATA-3 AND CK-14 IHC EXPRESSION IN UROTHELIAL CARCINOMA AND ITS CLINICOPATHOLOGICAL CORRELATION

Anjana Sankhwar, Neeta Verma, Jitendra Kumar Vimal, Madhu Kumar, Suresh Babu, Atin Singhai, Vishwajeet Singh and Manoj Yadav

1. Department of Pathology & Urology, King George's Medical University, Lucknow, UP, India.

### Manuscript Info

#### Manuscript History

Received: 27 March 2025

Final Accepted: 30 April 2025

Published: May 2025

#### Key words:-

Urothelial Carcinoma, Histopathological Examination, Immunohistochemistry  
GATA3 and CK-14

### Abstract

**Background-** Bladder urothelial carcinoma, is considered the 7th most common cancer in males. Identifying reliable biomarkers like GATA3 and CK14 through immunohistochemical methods can aid in early detection, risk stratification, and personalized treatment strategies.

**Aims & Objectives:** Assessment of GATA3 and CK14 expression in urinary bladder carcinoma and correlation with clinical and histopathological variables, for both diagnostic and prognostic purposes.

**Methods and Materials:** This is prospective study, 80 clinically diagnosed cases of urothelial carcinoma were included in one year of duration. All the cases were histopathologically evaluated and immunohistochemically stained with GATA binding protein 3 and CK14.

**Results:** Out of 80 cases of urothelial carcinoma, the majority of patients were over 60 years of age. GATA3 expression was negative in 33 cases (41.25%), weak in 1 case (1.25%), moderate in 18 cases (22.5%), and strong in 28 cases (35%). Immunohistochemical (IHC) expression of CK14 was negative in most patients (82.5%), moderate in 6.25%, and strong in 8.75%. GATA3 expression showed a statistically significant correlation ( $P < 0.001$ ) with high tumor grade and muscle invasion as compared to low-grade, non-invasive tumors. CK14 expression was also significantly associated with muscle invasion, pronounced nuclear pleomorphism, and high mitotic activity ( $>10/10$  HPF). These markers can be effectively used to predict tumor grade and depth of invasion in biopsy samples based on morphological features, aiding in accurate diagnosis and appropriate clinical management.

**Conclusion:** Combining GATA-3 and CK-14 expression profiles can enhance understanding of urothelial carcinoma's histological subtype and aggressiveness, potentially guiding treatment and management strategies.

"© 2025 by the Author(s). Published by IJAR under CC BY 4.0. Unrestricted use allowed with credit to the author."

### Introduction:-

Bladder urothelial carcinoma ranks the tenth most frequent cancer world-wide overall for both genders.<sup>(1)</sup> Urinary bladder cancer was the most frequent cancer in urinary tract as about 14.2% of male's malignancies of urothelial origin according to Global Cancer Observatory.<sup>(2)</sup> Bladder cancer is a rare malignancy in the Indian population. As per the GLOBOCAN 2022 database, bladder cancer is the 17th most common malignancy in India about 3.1%.<sup>(3)</sup> The 5-year prevalence appears to be 3.57 per 100,000 population leading to about 11,000 deaths each year.<sup>(3)</sup> The incidence of bladder cancer is higher in males compared to females (Relative incidence being 4:1 in most urban

population-based cancer registries in India).<sup>(4)</sup> Bladder cancer is a disease with high heterogeneity in its pathology and clinical presentation. Tobacco consumption is the most important risk factor in bladder cancer. Risk for smokers is 3 to 4-fold higher compared to non-smokers and is estimated to cause 31% of bladder cancer deaths among men and 16% among women.<sup>(5,6)</sup> Generally, urothelial carcinoma is categorized into non-muscle-invasive bladder cancer (NMIBC) and muscle-invasive bladder cancer (MIBC) according to bladder wall invasion.<sup>(7)</sup> While NMIBC generally has a low risk of distant metastasis and better outcomes, MIBC is more aggressive and is more likely to metastasize. MIBC usually requires intensive management, which includes radical cystectomy with perioperative chemotherapy.<sup>(8,9)</sup> According to “Bladder Cancer Molecular Taxonomy Group,” molecular classification of muscle-invasive bladder carcinoma categorized to two main groups, luminal and basal with difference in biological and histological patterns and clinical manifestation.<sup>(10,11)</sup> It has been reported as immunohistochemical antibodies are useful indicators for both luminal and basal tumors. Luminal bladder carcinomas express markers of terminal differentiation as CK20, GATA3 and uroplakins; whereas, basal carcinomas can express basal types cytokeratin like CK5, CK6 and CK14 which act as markers of basal urothelial cells progenitor /stem cells.<sup>(12,13)</sup> In this study we aimed to use immunohistochemical markers GATA binding protein 3 (GATA-3) that has high sensitivity and specificity in identifying urothelial differentiation. Compared to other markers associated with urothelial cells, GATA-3 has a higher sensitivity than uroplakin III and a higher specificity than p63, S100P and thrombomodulin.<sup>(14-16)</sup> Thus, GATA-3 has been shown to be an important indicator for distinguishing UCs from other types of carcinomas.<sup>(17)</sup> CK 14, an acidic type I keratin, is a novel immunohistochemical marker found in the mitotically active basal cells of stratified epithelium. In addition, the expression of CK14 indicated the presence of a highly tumorigenic population of stem cells.<sup>(18)</sup> CK14 immunoreactivity was found to increase in the early stages of carcinogenesis and coincide with the development of malignant lesions in the urinary bladder. Their expression will be correlated with the patient clinicopathological parameters to explore their prognostic role.

### Aims & Objectives:-

To study the utility of GATA-3 and CK-14 immunohistochemical expression in urothelial carcinoma of urinary bladder. GATA-3 and CK 14 expression in correlation with clinicopathological aspect of urothelial carcinoma of urinary bladder.

### Materials and Methods:-

It was a retrospective prospective study conducted in the department of pathology with collaboration of urology department for 1 year of duration. A total of 80 clinically diagnosed cases of urothelial carcinoma that underwent transurethral resection or radical cystectomy were obtained. Inclusion criteria was included those patients who give consent to enrol in the study and follow up, availability of clinical details. Approval was obtained from the institutional ethical committee, and clinical data were obtained from case sheets of histologically diagnosed cases of urothelial carcinoma. Exclusion criteria was all poorly preserved slides, insufficient tumor tissue and patients with insufficient clinical and radiological details. Follow up of these cases will be done by patients visit to institute for follow up and from institute informative system. Tissue samples were received in our histopathology laboratory in 10% buffered formalin and were further processed. Haematoxylin and Eosin-stained slides were evaluated and reported as per the WHO/International Society of Urologic Pathology (ISUP) Classification of bladder tumor 2016. Special emphasis was laid on tumor type, grade, muscle invasiveness, divergent differentiation, necrosis, mitotic activity. Immunohistochemistry (IHC) for GATA-3 and CK14 was performed on a 4-5 µm thick section cut from formalin-fixed paraffin-embedded blocks. Staining and evaluation were done using monoclonal primary antibodies for GATA-3 (Clone: L 50-823). We used Bladder transitional carcinoma as a positive control for GATA-3. For negative control, primary antibody was omitted while performing immunohistochemical staining. Cytokeratin 14 (Clone: LL002) Mouse Monoclonal Antibody with positive tissue control is Prostate. Both positive and negative controls were included in every batch of Immunohistochemistry (IHC) staining. A negative tissue controls provide an indication of non-specific background staining

Immunohistochemical staining evaluation: GATA3 immunostaining interpretation nuclear staining for GATA3 was graded as weak, moderate, or strong, and negative [14]. CK14 immunostaining interpretation was positive CK14 immunostaining appears as brown cytoplasmic staining. The assessment included the following: Total immunostaining score (TIS) was calculated by multiplying percentage score (PS), and intensity score (IS): PS: 0 = no positive cells, 1 = any positive cell up to 10%, 2 = 10-50%, 3 = 51-80%, and 4 = more than 80%. IS: 0 = no colour reaction, 1 = mild intensity, 2 = moderate intensity, and 3 = strong intensity. TIS: 0-1 = negative, 2-3 = mild, 4-8 = moderate, and 9-12 = strong [15].

**Statistical Analysis:** Data management and analysis were performed using Statistical Package for Social Sciences (SPSS) 23. Numerical data were summarized using means and standard deviations or medians and ranges. Categorical data were summarized as percentages. Comparisons between the 2 groups with respect to normally distributed numeric variables were done. For categorical variables, differences were analysed with (Chi-square) test. All p-values are two-sided.  $p < 0.05$  were considered significant.

### Results:-

This study included 80 cases of urothelial carcinoma with majority of patients belonging to age group over 60 years. A strong male predominance was observed, with approximately 75 cases (93.75%). Among these, 47 patients (58.75%) were from rural areas and were predominantly farmers by occupation. Regarding personnel habits, 32 cases (40%) were smokers only, while 28 cases (35%) reported both smoking and tobacco chewing. Alcohol consumption was noted in 13 cases (16.25%) and exclusive tobacco use was seen in 5 cases (6.25%) (Table: 1).

The most common presenting complaint was intermittent haematuria, observed in 78 cases (97.5%), followed by obstructive urinary symptoms in 24 cases (30 %) and burning micturition. in 20 cases (25%).

Tumor location was most frequently in the right posterolateral wall 36 cases (45%) followed by the left posterolateral wall, 24 cases (30%) and left lateral wall, 20 cases (25%). Transurethral Resection of Bladder Tumour (TURBT) was performed in 79 cases (98.75%), while radical cystectomy was performed in only 1 case (1.25%). Most patients received chemotherapy (approximately 42.50%), followed by BCG therapy (3.75%) and radiotherapy (2.5%). Regarding Outcome, 36 patients (45.0%) had died, while 44 patients (55.0%) were alive.

Histopathologically 66.25% of cases diagnosed as high-grade urothelial carcinoma and 33.75% were low-grade urothelial carcinoma. Regarding the depth of invasion, 19 cases (23.75%) showed lamina propria invasion, 34 cases (42.5%) had muscle invasion and 27 cases (33.75%) were non-invasive. Lymphovascular invasion (LVI) was present in 23 cases (28.75%), perineural invasion (PNI) in 11 cases (13.75%) and necrosis in 52.50% patients. (Figure 1)

GATA3 expression was negative in 33 cases (41.25%), moderate in 18 cases (22.50%), and strong in 28 cases (35.0%) of urothelial carcinoma (UC). CK-14 expression was negative in 82.5%, moderate in 6.25%, and strong in 8.75% of UC. (Table 2)

Low-grade tumors without lymphatic invasion (LVI), perineural invasion (PNI), or necrosis were significantly associated with moderate to strong GATA3 expression. Negative and weak GATA3 expression was observed in high grade tumors with marked nuclear pleomorphism and high mitotic activity ( $>10/10\text{HPF}$ ) (Figure 2)

Alive patients had significantly higher GATA3 expression were detected. A strong statistical association was observed between GATA3 expression and histopathological parameters with grades, invasion, LVI, necrosis, and survival status (P-value of  $<0.001$ ) (Table 3)

Muscle invasive tumors showed variable CK14 expression (weak to strong). Low grade tumors with absence of lymphatic invasion (LVI), perineural invasion (PNI), and necrosis was associated with higher CK14 expression. (Figure 3) (Table 4)

In deceased patients, significant CK14 expression was observed with LVI, perineural invasion (PNI) and necrosis with a p-values of  $<0.001$ , while other parameters such as grade, nuclear pleomorphism, mitosis and overall outcome did not show a statistically significant association.

Comparison of GATA3 and CK14 expression with tumor grade, lamina propria invasion, muscle invasion, necrosis and PNI showed a statistically significant association (p-value of  $<0.001$ ). In muscle invasive tumors there was a higher prevalence of negative and weak GATA3 expression and a higher prevalence of weak to strong CK14 expression.

Among deceased patients with high-grade urothelial carcinoma (UC) showed 81.82% had negative GATA3 expression and remaining patients showed weak expression (18.18%). All deceased patients exhibited moderate CK14 expression and 57.14% showed strong CK14 expression. The comparison of GATA3 and CK14 expression with survival outcomes also demonstrated a statistically significant association (p-value of  $<0.001$ )

## Discussion:-

Bladder cancer can be categorized into different molecular subtypes, reflecting the heterogeneity of the disease. Gene expression profiling has identified at least three main subtypes: luminal, basal and double-negative. Luminal tumors are characterized by the high expression of terminally differentiated urothelial cell markers such as GATA3, CK20 and uroplakin, indicating differentiation towards umbrella cells.<sup>(19,20)</sup> Basal subtype tumors express markers like CK5/6 and CK14, typically found in mesenchymal stem cells and display characteristics of squamous and sarcomatous differentiation.<sup>(21)</sup> Recent studies have shown that the expression of GATA3 and CK5/6 can identify molecular subtypes in approximately 80-90% of cases.<sup>(19,22)</sup> The absence of either GATA3 or CK5/6 expression is linked to poorer survival, and the absence of both markers is strongly predictive of an adverse outcome.

Miyamoto et al., first highlighted the prognostic role of GATA3 in urothelial neoplasm, showing that its loss correlates with high-grade or muscle-invasive tumors, whereas strong GATA3 expression was independently associated with poor prognosis.<sup>(23)</sup> Our study also found a statistically significant correlation ( $P < 0.001$ ) between histological grade and GATA3 expression. Notably, patients with high grade or strong GATA3 expression showed better survival outcomes. In our study, 53 (66.25%), had a high-grade tumor, and 27 (33.75%) had a low-grade tumor, consistent with meta-analysis done by Lin et al. (2019) who found that squamous differentiation in UC was associated with high grade features and advanced stages pT3/T4.<sup>(24)</sup>

GATA3 expression in our study was absent in 33 patients (41.25%), weak in 1 (1.25%), moderate in 18 (22.5%), and strong in 28 (35%). Elzohery et al. (2021) similarly reported that 70% of UC cases lacked GATA3 expression, while 30% were positive.<sup>(25)</sup> Muscle-invasive tumors in our study showed weak GATA3 expression, while non-invasive and lamina-invasive tumors typically exhibited moderate to strong expression. These findings are consistent with those of Miyamoto et al., reinforcing that GATA3 loss is associated with muscle-invasive disease.<sup>(26)</sup> Additionally, weak or absent GATA3 expression was significantly associated with adverse histopathological features, including marked nuclear pleomorphism ( $P = 0.002$ ), high mitotic activity ( $>10/10$  HPF;  $P < 0.001$ ), necrosis ( $P = 0.019$ ).

CK14 expression, assessed through immunohistochemistry, showed weak to strong positivity in muscle-invasive tumors. In deceased patients, CK14 expression ranged from weak to strong. Elzohery et al. (2021) reported significant associations between histological subtype and CK14 expression ( $P < 0.001$ ), with positive staining in 64.3% of UC with squamous differentiation, 100% of pure squamous cell carcinoma (SCC), and none of the UC cases without squamous features. CK14 was 100% sensitive for SCC and 64.3% sensitive and 100% specific for UC with squamous differentiation. Gulmann et al. (2013) similarly reported CK14 expression in 100% of SCC, 74% of invasive UC with squamous features, and 27% of pure UC.<sup>(27)</sup>

In our study, CK14 expression significantly correlated with tumor stage ( $P = 0.001$ ), consistent with Jangir et al. (2019), who found that advanced-stage, muscle-invasive bladder cancers expressing basal markers CK14 and CK5/6 often exhibited squamous differentiation and shorter survival.<sup>(28)</sup> Interestingly, a reciprocal pattern of expression was observed between GATA-3 and CK-14, reinforcing the concept of distinct molecular subtypes within UC. Tumors with high GATA-3 and absent CK-14 expression typically showed less aggressive features, whereas those with low or absent GATA-3 and positive CK-14 were more likely to be high grade and muscle invasive. These findings are consistent with molecular classifications that define luminal and basal UC, where basal tumors, characterized by CK-14 and other basal markers, portend a more aggressive course and distinct response to chemotherapy and immunotherapy (Seiler et al., 2017).<sup>(29)</sup>

The prognostic significance of these markers also extends to therapeutic stratification. Basal-type tumors (CK-14 positive) may demonstrate better responsiveness to neoadjuvant chemotherapy and immune checkpoint inhibitors, whereas luminal tumors (GATA-3 positive) tend to respond to targeted therapies, such as FGFR inhibitors (Kim et al., 2019).<sup>(30)</sup> Therefore, incorporating IHC assessment of GATA-3 and CK-14 into routine pathological evaluation may aid in prognostication and guide therapeutic decisions. Despite these promising results, retrospective nature and relatively small sample size may limit generalizability. Future prospective studies with molecular profiling could validate and refine the prognostic utility of these markers.

## Conclusion:-

This study highlights the diagnostic and prognostic significance of GATA3 and CK14 immunohistochemical markers in urothelial carcinoma. GATA3 expression was significantly associated with lower tumor grade, non-invasiveness, and improved survival outcomes, making it a valuable marker for favourable prognosis. In contrast, CK14 expression correlated with high-grade, muscle-invasive tumors and adverse histopathological features such

as LVI, PNI, necrosis, and high mitotic activity. The inverse relationship between GATA3 and CK14 expression underscores their potential utility in tumour subtyping. Incorporating these markers into routine histopathological assessment can improve the accuracy of tumour grading and staging, particularly in limited biopsy samples, and guide more effective treatment strategies.

#### Figures:-

**Fig. 1:-** Histopathology of urothelial carcinoma A. Low grade (H&E Stain,100X) B. High grade(H&E Stain,400X) C.Mucle Invasive (H&E Stain,400X).



**Figure 2:-** Immunohistochemical expression of GATA3 in Urothelial Carcinoma A. Strong expression in low grade B. Moderate expression in high grade C. weak expression in high grade(IHC Stain,100X).



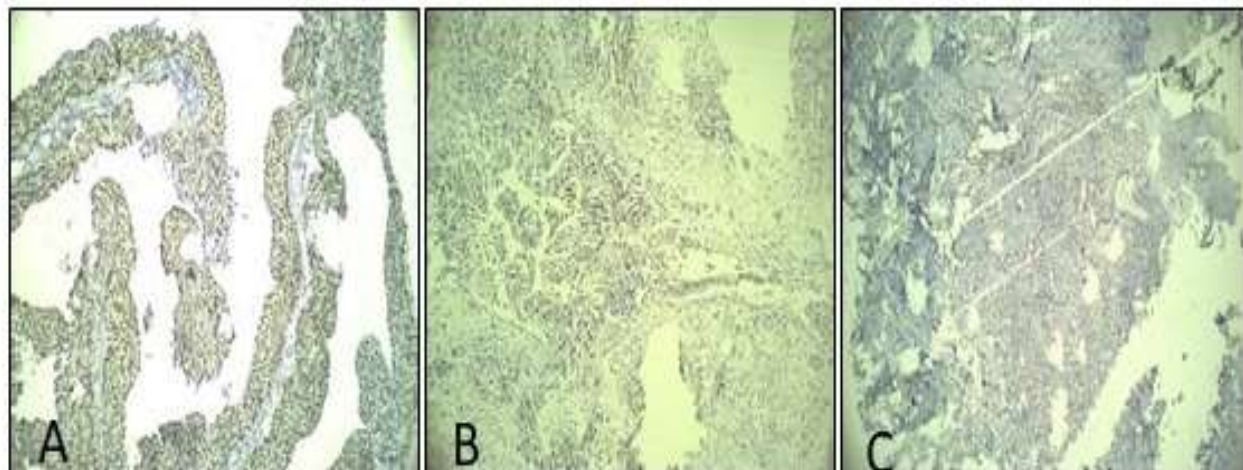

**Figure 3:-** Immunohistochemical expression of CK-14 in Urothelial Carcinoma A. Negative expression in low grade B. Moderate expression in high grade C. Strong expression in high grade(IHC Stain,100X)

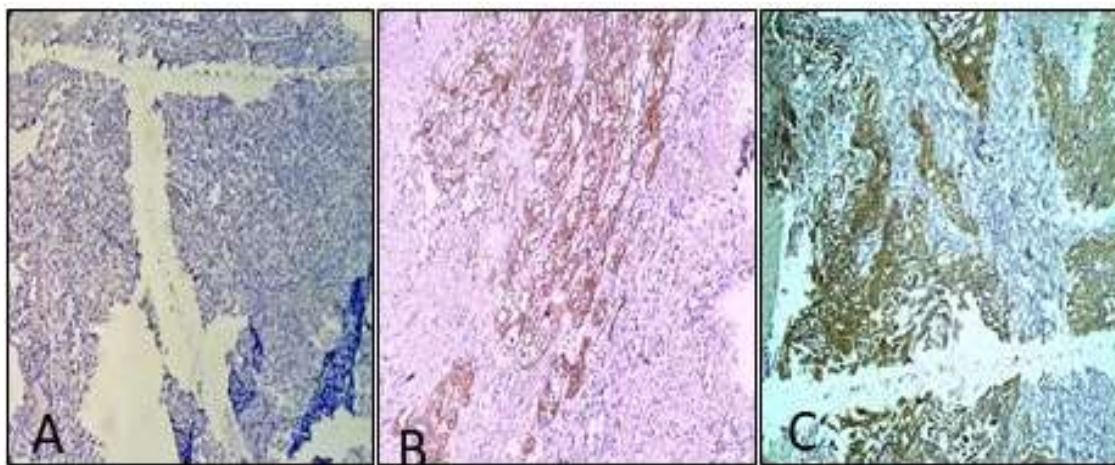

**Tables:-****Table 1:-** Demographic baseline characters of patients.

	Demographic Profile	Number(N)	%
Age	21-40 years	2	2.50
	41-60 years	25	31.25
	>60 years	53	66.25
Gender	Male	75	93.75
	Female	5	6.25
Personal habits (addiction)	Smoking and tobacco	28	35.00
	Smoking only	32	40.00
	Tobacco only	5	6.25
	Alcohol	13	16.25
Clinical Features	Obstructive symptoms	24	30.00
	Intermittent hematuria	78	97.50
	Burning micturition	20	25.00
	Pain abdomen	19	23.75

**Table 2:-** Distribution of patients with Histopathology & Immunohistochemistry (GATA3 and CK-14 Expression).

	Grade	Number(N)	Percentage (%)
Urothelial carcinoma	Low	27	33.75
	High	53	66.25
	Intensity		
IHC (GATA 3)	Negative	33	41.25
	Weak	1	1.25
	Moderate	18	22.50
	Strong	28	35.00
IHC (CK14)	Negative	66	82.50
	Weak	2	2.50
	Moderate	5	6.25
	Strong	7	8.75

**Table 3:-** Comparison of GATA3 expression with histopathological parameters.

		IHC (GATA 3)									
		Negative (n=33)		Weak (n=1)		Moderate (n=18)		Strong (n=28)		Chi Sq.	p- Value
Grade	Low	0	0.00	0	0.00	9	50.00	18	64.29	31.12	<0.001
	High	33	100.00	1	100.00	9	50.00	10	35.71		



<b>Invasion</b>	Lamina	0	0.00	0	0.00	9	50.00	10	35.71	81.60	<0.001
	Muscle	33	100.00	1	100.00	0	0.00	0	0.00		
	Noninvasive	0	0.00	0	0.00	9	50.00	18	64.29		
<b>Nuclear pleomorphism</b>	Weak	0	0.00	0	0.00	8	44.44	18	64.29	69.18	<0.001
	Moderate	1	3.03	0	0.00	8	44.44	8	28.57		
	Marked	32	96.97	1	100.00	1	5.56	1	3.57		
<b>Mitosis</b>	Score 1	0	0.00	0	0.00	9	50.00	18	64.29	69.83	<0.001
	Score 2	1	3.03	0	0.00	8	44.44	9	32.14		
	Score 3	32	96.97	1	100.00	1	5.56	1	3.57		
<b>LVI</b>	Present	21	63.64	0	0.00	1	5.56	1	3.57	33.40	<0.001
	Absent	12	36.36	1	100.00	17	94.44	27	96.43		
<b>PNI</b>	Present	11	33.33	0	0.00	0	0.00	0	0.00	18.16	<0.001
	Absent	22	66.67	1	100.00	18	100.00	28	100.00		
<b>Necrosis</b>	Present	32	96.97	1	100.00	2	11.11	7	25.00	47.93	<0.001
	Absent	1	3.03	0	0.00	16	88.89	21	75.00		
<b>Outcome</b>	Alive	5	15.15	1	100.00	15	83.33	23	82.14	33.63	<0.001
	Dead	27	81.82	0	0.00	3	16.67	6	21.43		

**Table 4:-** Comparison of IHC (CK 14) expression with histopathological parameters.

		Immunohistochemistry (CK-14)									
		Negative (n=66)		Weak (n=2)		Moderate (n=5)		Strong (n=7)		Chi Sq.Test	p- Value
		n	%	n	%	n	%	n	%		
Grade	Low	27	40.91	0	0.00	0	0.00	0	0.00	8.65	0.034
	High	39	59.09	2	100.00	5	100.00	7	100.00		
Invasion	Lamina	19	28.79	0	0.00	0	0.00	0	0.00	22.96	0.001
	Muscle	20	30.30	2	100.00	5	100.00	7	100.00		
	Noninvasive	27	40.91	0	0.00	0	0.00	0	0.00		
Nuclear pleomorphism	Mild	26	39.39	0	0.00	0	0.00	0	0.00	20.23	0.003
	Moderate	14	21.21	2	100.00	0	0.00	1	14.29		
	Marked	24	36.36	0	0.00	5	100.00	6	85.71		
Mitosis	Score1	27	40.91	0	0.00	0	0.00	0	0.00	19.18	0.004
	Score2	17	25.76	0	0.00	0	0.00	1	14.29		
	Score3	21	31.82	2	100.00	5	100.00	6	85.71		
LVI	Present	14	21.21	1	50.00	4	80.00	4	57.14	11.44	0.010
	Absent	52	78.79	1	50.00	1	20.00	3	42.86		
PNI	Present	3	4.55	1	50.00	5	100.00	2	28.57	46.95	<0.001
	Absent	63	95.45	1	50.00	0	0.00	5	71.43		
Necrosis	Present	29	43.94	2	100.00	5	100.00	6	85.71	11.37	0.010
	Absent	37	56.06	0	0.00	0	0.00	1	14.29		
Outcome	Alive	40	60.61	1	50.00	0	0.00	3	42.86	7.39	0.061
	Dead	26	39.39	1	50.00	5	100.00	4	57.14		

**References:-**

1. Mukherjee D, Dey S, Chatterjee S, Mondal M, Singh D, Sinha MG. Expression of GATA3, p63, E-cadherin and Her2Neu immunohistochemical stains in urothelial carcinoma and their relationship with histological grading and prognosis - a cross-sectional study. Int J Med Sci Res. 2024;18(4):13-8.
2. Ferlay J, Ervik M, Lam F, Laversanne M, Colombet M, Mery L, et al. Global cancer observatory: cancer today. Lyon, France: International Agency for Research on Cancer; 2024.
3. International Agency for Research on Cancer. India fact sheets [Internet]. 2024

4. National Centre for Disease Informatics and Research. Three Year Report of Population Based Cancer Registries: 2012-2014. Incidence, distribution, trends in incidence rates and projections of burden of cancer. Bengaluru: NCDIR-NCRP ICMR; 2016.
5. Bourke L, Bauld L, Bullen C, et al. E-cigarettes and urologic health: a collaborative review of toxicology, epidemiology, and potential risks. *BJU Int.* 2017; 71:915-23.
6. Wu X, Ros MM, Gu J, Kiemeny L. Epidemiology and genetic susceptibility to bladder cancer. *BJU Int.* 2008; 102:1207-15.
7. McConkey DJ, Choi W. Molecular subtypes of bladder cancer. *Curr Oncol Rep.* 2018;20(8):77.
8. Gakis G. Management of muscle-invasive bladder cancer in the 2020s: challenges and perspectives. *Eur Urol Focus.* 2020;6(4):632-8.
9. Flaig TW, Spiess PE, Agarwal N, et al. Bladder cancer, version 3.2020, NCCN clinical practice guidelines in oncology. *J Natl Compr Canc Netw.* 2020;18(3):329-54.
10. Robertson AG, Kim J, Al-Ahmadie H, Bellmunt J, Guo G, Cherniack AD, et al. Comprehensive molecular characterization of muscle-invasive bladder cancer. *Cell.* 2017;171(3):540-56. e25.
11. Kamoun A, De Reyniès A, Allory Y, Sjö Dahl G, Robertson AG, Seiler R, et al. A consensus molecular classification of muscle-invasive bladder cancer. *Eur Urol.* 2020;77(4):420-33.
12. Sanguedolce F, Zanelli M, Palicelli A, Ascani S, Zizzo M, Cocco G, et al. Are we ready to implement molecular subtyping of bladder cancer in clinical practice? Part 2: subtypes and divergent differentiation. *Int J Mol Sci.* 2022;23(13):7844.
13. Sanguedolce F, Zanelli M, Palicelli A, Ascani S, Zizzo M, Cocco G, et al. Are we ready to implement molecular subtyping of bladder cancer in clinical practice? Part 1: general issues and marker expression. *Int J Mol Sci.* 2022;23(13):7819.
14. Ko LJ, Yamamoto M, Leonard MW, et al. Murine and human T-lymphocyte GATA-3 factors mediate transcription through a cis-regulatory element within the human T-cell receptor delta gene enhancer. *Mol Cell Biol.* 1991;11(6):2778-84.
15. Asselin-Labat ML, Sutherland KD, Barker H, et al. Gata-3 is an essential regulator of mammary-gland morphogenesis and luminal-cell differentiation. *Nat Cell Biol.* 2007;9(2):201-9.
16. Grote D, Souabni A, Busslinger M, et al. Pax 2/8-regulated Gata3 expression is necessary for morphogenesis and guidance of the nephric duct in the developing kidney. *Development.* 2006;133(1):53-61.
17. Pons F, Orsola A, Morote J, Bellmunt J. Variant forms of bladder cancer: basic considerations on treatment approaches. *Curr Oncol Rep.* 2011;13(3):216-21.
18. Volkmer JP, Sahoo D, Chin RK, Ho PL, Tang C, Kurtova AV, et al. Three differentiation states risk-stratify bladder cancer into distinct subtypes. *Proc Natl Acad Sci U S A.* 2012;109(6):2078-83.
19. Guo CC, Bondaruk J, Yao H, Wang Z, Zhang L, Lee S, et al. Assessment of luminal and basal phenotypes in bladder cancer. *Sci Rep.* 2020;10(1):9743.
20. Damrauer JS, Hoadley KA, Chism DD, Fan C, Tiganelli CJ, Wobker SE, et al. Intrinsic subtypes of high-grade bladder cancer reflect the hallmarks of breast cancer biology. *Proc Natl Acad Sci U S A.* 2014;111(8):3110-5.
21. Blaveri E, Brewer JL, Roydasgupta R, Fridlyand J, DeVries S, Koppie T, et al. Bladder cancer stage and outcome by array-based comparative genomic hybridization. *Clin Cancer Res.* 2005;11(19 Pt 1):7012-22.
22. Dadhania V, Zhang M, Zhang L, Bondaruk J, Majewski T, Siefker-Radtke A, et al. Meta-analysis of the luminal and basal subtypes of bladder cancer and the identification of signature immunohistochemical markers for clinical use. *EBioMedicine.* 2016; 12:105-17.
23. Liu H, Shi J, Wilkerson ML. Immunohistochemical evaluation of GATA3 expression in tumors and normal tissues: a useful immunomarker for breast and urothelial carcinomas. *Am J Clin Pathol.* 2012;138(1):57-64.
24. Lin X, Deng T, Wu S, Lin SX, Wang D, Wu CL. The clinicopathological characteristics and prognostic value of squamous differentiation in patients with bladder urothelial carcinoma: a meta-analysis. *World J Urol.* 2020;38(2):323-33.
25. Elzohery N, Ismael NS, Khairy RA, Soliman SAM. Expression of GATA3 and Cytokeratin 14 in urinary bladder carcinoma (histopathological and immunohistochemical study). *Open Access Maced J Med Sci.* 2021;9(A):858-64.
26. Miyamoto H, Izumi K, Yao JL, Li Y, Yang Q, McMahon LA, et al. GATA binding protein 3 is downregulated in bladder cancer yet strong expression is an independent predictor of poor prognosis in invasive tumor. *Hum Pathol.* 2012;43(12):2033-40.
27. Gulmann C, Paner GP, Parakh RS, Hansel DE, Shen SS, Ro JY, et al. Immunohistochemical profile to distinguish urothelial from squamous differentiation in carcinomas of urothelial tract. *Hum Pathol.* 2013;44(2):164-72.



28. Jangir H, Nambirajan A, Ranjit AS, Sahoo K, Dinda AK, Nayak B, et al. Prognostic stratification of muscle invasive urothelial carcinomas using limited immunohistochemical panel of GATA3 and cytokeratins 5/6, 14 and 20. *Ann Diagn Pathol.* 2019; 43:151397.
29. Seiler R, Ashab HAD, Erho N, van Rhijn BW, Winters B, Douglas J, et al. Impact of molecular subtypes in muscle-invasive bladder cancer on predicting response and survival after neoadjuvant chemotherapy. *Eur Urol.* 2017;72(4):544–554.
30. Kim J, Akbari M, McConkey DJ. Bladder cancer molecular subtypes in the immunotherapy era. *Curr Opin Urol.* 2019;29(3):243–250.