Journal Homepage: -www.journalijar.com

INTERNATIONAL JOURNAL OF ADVANCED RESEARCH (IJAR)

Article DOI:10.21474/IJAR01/21078
DOI URL: http://dx.doi.org/10.21474/IJAR01/21078

RESEARCH ARTICLE

HEMOPHILIC PSEUDOTUMORS: A RARE COMPLICATION OF HEMOPHILIA

Nezha Ouazzani Taibi[1], Al Mahdi Awab[3], Mohamed Khorassani[2] , Hamid Mohammadine[4] and Nabil Moatassim Billah[1]

1. Department of Radiology, Local UniversitaryHospital - Les Ambassadeurs, Rabat.
2. Department of Clinical Hematology, Mohammed V Military Teaching Hospital-Rabat
3. Department of Anaesthesia and Intensive Care,Local UniversitaryHospital - Les Ambassadeurs, Rabat
4. Departement of Surgery, Local Universitary Hospital -Les Ambassadeurs -Rabat.

Manuscript Info

Manuscript History
Received: 04 April 2025
Final Accepted: 07 May 2025
Published: June 2025

Key words:-
Pseudotumors, Hemophilia, Intraosseoushematoma

Abstract

Background: Hemophilic pseudotumor is a rare but potentially severe complication of hemophilia, seen in 1–2% of patients with severe forms of the disease, particularly in the absence of early prophylactic treatment. These lesions present as slowly expanding, encapsulated hematomas, most commonly located in long bones.

Case Presentation: We report the case of a 38-year-old man with severe hemophilia A under prophylactic factor VIII therapy, who developed a right iliac bone pseudotumor complicated by an iliopsoas hematoma. CT revealed multiloculated hemorrhagic collections eroding the iliac bone and compressing adjacent organs. Surgical drainage and resection were performed under factor VIII coverage, with favorable postoperative outcomes.

Conclusion: Although rare, hemophilic pseudotumor should be considered in patients with hemophilia presenting with erosive bone lesions or soft tissue masses. Imaging plays a key role in diagnosis and management planning.

"© 2025 by the Author(s). Published by IJAR under CC BY 4.0. Unrestricted use allowed with credit to the author."

Introduction:-

Hemophilic pseudotumors are rare, occurring in approximately 1–2% of patients with severe hemophilia [1]. They most commonly affect long bones such as the femur, pelvis, and tibia in adult patients and arise from repeated, untreated bleeding episodes that evolve into chronic, encapsulated hematomas. Their incidence has significantly decreased with the widespread implementation of prophylactic factor replacement therapy.

Case Report

A 38-year-old male with severe hemophilia A, receiving prophylactic factor VIII therapy, presented with abdominal distension and tenderness. His history included hemophilic arthropathy of both knees and elbows and a right total hip arthroplasty. He had been under follow-up for a pseudotumor of the right iliac bone associated with a psoas muscle hematoma for the past year.

On examination, the patient was afebrile, with a tender epigastric mass, joint stiffness in both knees and elbows, and walked with assistance. General condition was preserved.

Corresponding Author:-Nezha Ouazzani Taibi
Address**:-**Department of Radiology, Hôpital Universitaire de Proximité - Les Ambassadeurs, Rabat.

A contrast-enhanced abdominopelvic CT scan revealed:

1. Confluent centromedullary osteolytic lesions in the right iliac wing with cortical thinning and breakthrough;
2. A large, encapsulated hemorrhagic collection in the iliacus muscle measuring 7.6 × 7.0 × 11.0 cm.
3. Endosteal scalloping of the iliac wing with adjacent calcifications.
4. A second heterogenous hemorrhagic collection extending from the right psoas muscle into the abdomen, measuring 11.5 × 7.0 × 14.0 cm;
5. Mass effect on the right external iliac vessels, bladder, and sigmoid colon without direct invasion.

Imaging Findings

1. **Figure 1:** Coronal contrast-enhanced abdominopelvic CT (parenchymal window) – Confluent hemorrhagic collections in the left psoas and iliacus muscles (black arrow).
2. **Figure 2:** Axial contrast-enhanced CT (parenchymal window) – Encapsulated hemophilic pseudotumor of the right iliac bone eroding the iliac wing with calcifications (black arrow).
3. **Figure 3:** Axial contrast-enhanced CT (bone window) – Pseudotumor with cortical thinning, endosteal scalloping, and cortical breakthrough (white arrow).

Surgical Management and Outcome

Given the erosive nature and risk of iliac fracture, surgical drainage and resection of the pseudotumor were performed via a right lower abdominal laparotomy. The procedure was done under anesthetic monitoring and perioperative factor VIII coverage.

The postoperative course was uneventful, with no bleeding. Control CT showed significant reduction in the size of both intraperitoneal collections.

Discussion:-

Hemophilic pseudotumors may develop in intraosseous, subperiosteal, or soft tissue locations. They can remain asymptomatic for long periods, allowing considerable growth. Presenting symptoms may include pain, swelling, fractures, neurovascular compression, superinfection, or hemorrhagic rupture [2,3].

Intraosseous pseudotumors typically involve the femur, pelvis, or tibia. Radiographs show well-defined, unilocular or multilocular expansile osteolytic lesions with peripheral sclerosis and possible soft tissue extension. CT is useful for assessing bone fragility and guiding surgery. MRI reveals multiloculated lesions with signal heterogeneity reflectingdifferents hemorrhage stages. Differential diagnoses include aneurysmal bone cysts, unicameral cysts, brown tumors, desmoplastic fibroma, and slow-growing malignancies (e.g., plasmacytoma, metastases, chondrosarcoma).

Subperiosteal pseudotumors elevate the periosteum and cause chronic mass effect, leading to cortical scalloping. CT and MRI effectively visualize periosteal detachment. Thick radial bony trabeculae are suggestive.

Soft tissue pseudotumors are most commonly seen in the thigh, gluteal region, and iliopsoas muscle. On radiography, they appear as dense masses with or without calcifications. Adjacent bone may show erosion or destruction. Ultrasound assists in volume assessment and monitoring. CT and MRI define lesion extent and relationships with adjacent neurovascular structures.

Treatment begins with immobilization and coagulation factor replacement [4]. Surgical excision may be necessary in non-responders and can be preceded by embolization. Radiotherapy is reserved for non-surgical candidates [5]. Biopsy or drainage is contraindicated due to the risk of perforation or infection [2].

Conclusion:-

Although rare, hemophilic pseudotumors should be considered in hemophilia patients presenting with large, erosive juxta-osseous masses. Timely diagnosis through imaging is essential to avoid complications such as fracture, neurovascular compression, or rupture. Multidisciplinary management is crucial for optimal outcomes.

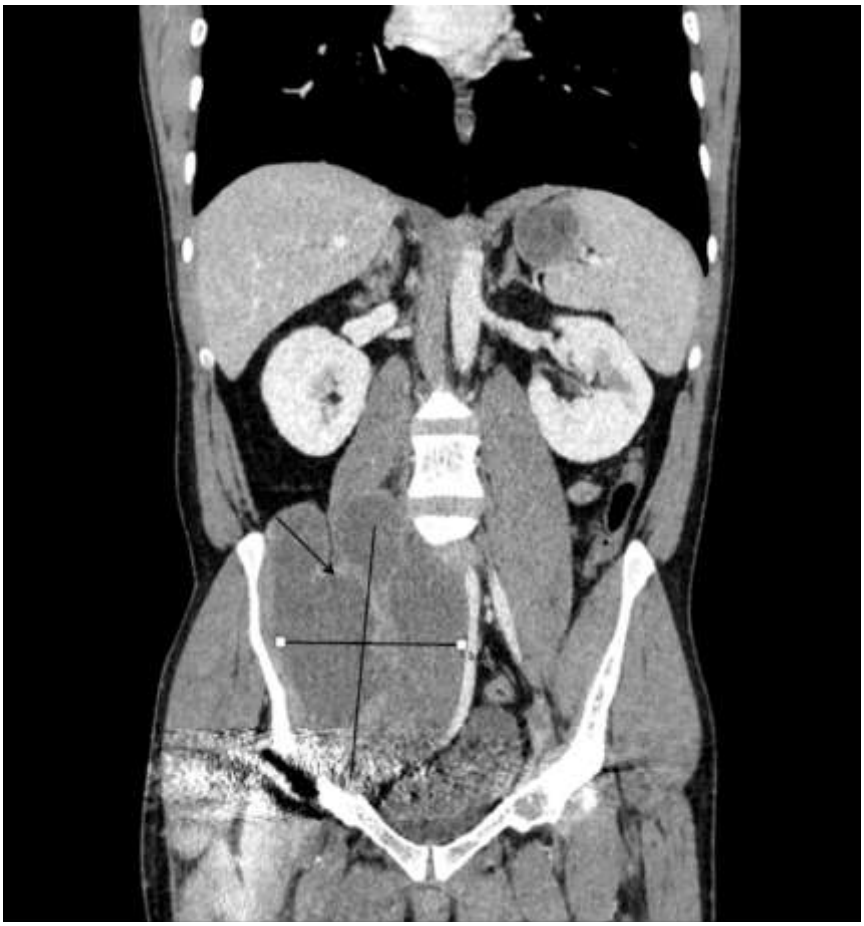

Figure 1:-

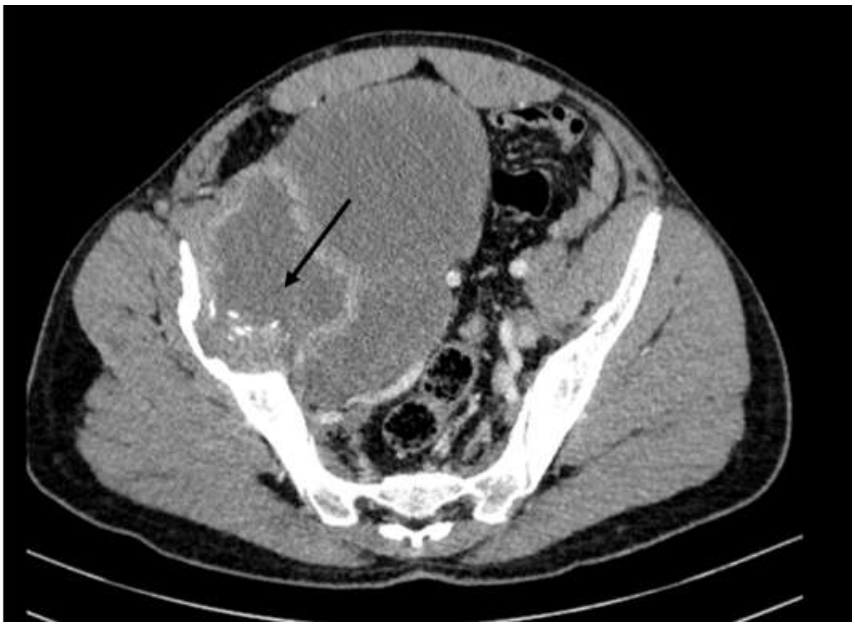

Figure 2:-

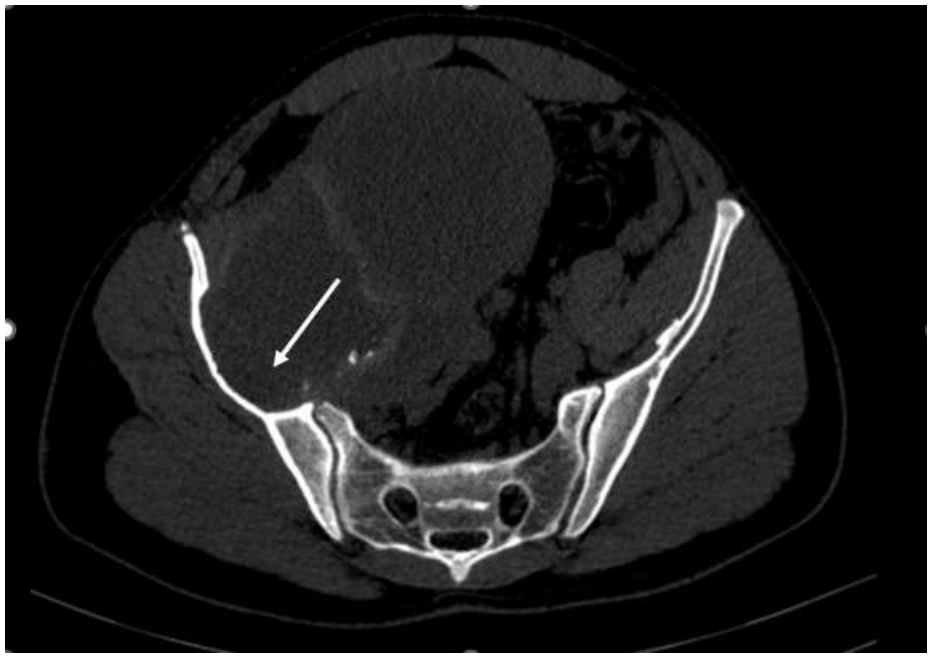

Figure 3:-

Conflict of Interest:
None declared.

Funding:
None.

Ethical Statement:
Informed consent was obtained from the patient for publication.

Author Contributions:
All authors contributed equally to the drafting and revision of the manuscript.

References:-

1. Park JS, Ryu KN. Hemophilic pseudotumor involving the musculoskeletal system: spectrum of radiologic findings. AJR Am J Roentgenol. 2004;183(1):55–61.
2. Geyskens W, Vanhoenacker FM, Van der Zijden T, et al. MR imaging of intraosseous hemophilic pseudotumor: case report and literature review. JBR-BTR. 2004;87(6):289–93.
3. Magallon M, Monteagudo J, Altisent C, et al. Hemophilic pseudotumor: multicenter experience over a 25-year period. Am J Hematol.1994;45(2):103–8.
4. Caviglia HA, Fernandez-Palazzi F, Gilbert MS. Hemophilic pseudotumors of the limbs and their percutaneous treatment. Haemophilia. 2002;8(3):402–6.
5. Espandar R, Heidari P, Rodriguez-Merchan EC. Management of hemophilic pseudotumors with special emphasis on radiotherapy and arterial embolization. Haemophilia.2009;15(2):448–57.