



Journal Homepage: - [www.journalijar.com](http://www.journalijar.com)

## INTERNATIONAL JOURNAL OF ADVANCED RESEARCH (IJAR)

Article DOI: 10.21474/IJAR01/21165

DOI URL: <http://dx.doi.org/10.21474/IJAR01/21165>



### RESEARCH ARTICLE

## MANAGEMENT OF PERI-IMPLANTITIS: A LITERATURE REVIEW ON DIAGNOSIS, THERAPY, AND LONG-TERM MAINTENANCE

Ganesh A.<sup>1</sup>, K. Rajapandian<sup>2</sup>, S. Lochini<sup>3</sup>, P.L. Ravi Shankar<sup>4</sup>, K. Kalaivani<sup>2</sup>, A.V. Saravanan<sup>5</sup>, P.S. Viola Esther<sup>6</sup> and K. Gayathri<sup>6</sup>

1. Under Graduate Student SRM Kattankulathur Dental College and Hospital, Potheri.
2. Associate Professor SRM Kattankulathur Dental College and Hospital, Potheri.
3. Post Graduate Student SRM Kattankulathur Dental College and Hospital, Potheri.
4. Professor and HOD, SRM Kattankulathur Dental College and Hospital, Potheri.
5. Professor, SRM Kattankulathur Dental College and Hospital, Potheri.
6. Assistant Professor, SRM Kattankulathur Dental College and Hospital, Potheri.

### Manuscript Info

#### Manuscript History

Received: 12 April 2025

Final Accepted: 15 May 2025

Published: June 2025

#### Key words:-

Peri-Implantitis, Dental Implants, Implant Complications, Diagnosis, Non-Surgical Therapy, Regenerative Surgery, Maintenance Protocols, Biofilm Control, Er:YAG Laser, CIST Protocol

### Abstract

Peri-implantitis is a biologically mediated, inflammatory disease that undermines the long term survival of dental implants by causing progressive bone loss within osseointegrated fixtures. Although implant-supported prostheses have achieved more than 90% long-term survival, prevalence of peri-implantitis continues to increase, with about 22% of patients developing the disease within a decade of implant placement. The current evidence-based review literature discussed modern strategies for diagnosis, treatment, and long-term management of peri-implantitis. The disease is a multi factorial effect of interaction among microbial biofilms, host immune response, genetic susceptibility, and iatrogenic variables. Diagnosis is confirmed on the basis of a combination of clinical parameters and sophisticated modalities such as cone-beam computed tomography, MMP-8 biomarker assays, and microbial PCR analysis. Treatment depends on the stage of the disease: early peri-implantitis can be managed non-surgically by mechanical debridement, antiseptics, and lasers, whereas advanced disease most commonly requires resective or regenerative surgical interventions based on defect morphology. The Cumulative Interceptive Supportive Therapy (CIST) protocol is an evidence-based clinical strategy for intervention. Emerging technologies such as antibacterial surface coatings, photodynamic therapy, and artificial intelligence augmented diagnostics have the potential to enhance clinical outcomes. Yet, long-term success is dependent significantly on organized maintenance such as three-month recall visits, professional biofilm control, and radiographic surveillance. This review emphasizes the value of incorporating conventional and innovative therapies into a stage-specific, prevention-based model for optimizing peri-implant health and preventing implant loss.

"© 2025 by the Author(s). Published by IJAR under CC BY 4.0. Unrestricted use allowed with credit to the author."

**Corresponding Author:- K. Rajapandian**

Address:- Associate Professor SRM Kattankulathur Dental College and Hospital, Potheri.

## Introduction:-

Dental implants have transformed oral rehabilitation with the provision of long-term, functional, and cosmetically acceptable solutions to tooth loss. With survival rates of more than 90% at 10 years, as determined by Pjetursson et al. (2012), implant-retained prostheses are now widely accepted worldwide as the gold standard for the replacement of missing teeth [1]. Their widespread global use is not only a sign of surgical progress but also patient satisfaction and long-term functional success.

But this therapeutic success comes at a biological price. Peri-implantitis, or inflammation of the peri-implant tissues followed by bone loss, has emerged as a major clinical problem around the practice of implant dentistry. While the disease can still remain undetected in its initial stages, its progression could be rapid and would eventually compromise the stability and survival of the implant. As noted by Smeets et al. (2014), peri-implantitis is a distinct clinical entity with a complex interrelation of risk factors that make both its diagnosis and treatment challenging [2].

The burden of an epidemiological nature is high. Derks and Tomasi (2015) state that about 22% of patients develop peri-implantitis during a period of ten years post-implant placement. Interestingly, patients with systemic risk factors—e.g., diabetes or smoking history—have a 3.2× greater chance of developing the disease, highlighting the need for patient selection and continuous risk evaluation [3].

In addition to its clinical implication, peri-implantitis also plays a huge economic impact.

Salvi et al. (2017) indicated that the treatment of advanced lesions may cost as much as 350% higher than preventive treatment, often requiring complex retreatment or surgery [4]. Such repeated treatment can be detrimental to patient satisfaction, prolong healing, and diminish the perceived value of implant therapy. Current research has highlighted the contribution of avoidable iatrogenic factors. Wilson (2009) identified the presence of residual cement, commonly unseen under the prosthetic margins, as being accountable for 81% of the initial cases of peri-implantitis [5]. This has generated renewed interest in careful prosthetic technique and careful observation after the placement.

Microbiologically, the disease is most directly linked to specific pathogens that promote inflammatory breakdown. It has been shown through research that pathogens such as *Porphyromonas gingivalis* and *Staphylococcus aureus* have virulence factors that are capable of compromising host tissues and promoting inflammation within the peri-implant space [6]. While this microbial insult is not implant-specific, it appears to progress more quickly because of the absence of periodontal ligament defenses and the relatively compromised blood supply around the implant interface [2].

## Aim of the Review:-

In light of these growing concerns, this literature review seeks to synthesize current clinical and scientific perspectives on peri-implantitis treatment. It surveys current diagnostic methods, critically assesses non-surgical and surgical treatment options, and highlights the importance of early prevention, prosthetic planning, and long-term maintenance protocols. Through the integration of evidence from landmark studies, this review offers clinicians a stage-specific, evidence-based strategy to minimize disease progression and enhance implant survival.

## Etiology and Pathogenesis

Peri-implantitis pathogenesis is a triad of factors: microbial colonization, host immune response, and biomechanical overload. Natural teeth have a periodontal ligament that prevents pathogens from traveling freely along the implant-bone interface [2].

## Microbial Factors

Gram-negative anaerobes prevail: *Porphyromonas gingivalis* has collagenases that break down connective tissue [6]. *Staphylococcus aureus* in 28% of cases increases inflammation through lipoteichoic acid [7]. Biofilms quickly develop on rough surfaces of titanium, particularly in micro gaps at abutment connections [2]

## Host Factors

Primary risk modulators are Genetic susceptibility is significant, especially IL-1 gene polymorphisms like IL-1β +3953 and IL-1α -889, which have been reported to increase TNF-α production, enhancing susceptibility to peri-implant inflammation and bone loss [8].

Systemic conditions: Diabetes (HbA1c >7%) affects neutrophil function [9]. Smoking decreases tissue perfusion by 40% [10].

### **Iatrogenic Triggers**

Endoscopic study of failed implants supports the link between residual cement and 81% of early-onset peri-implantitis patients. [11]. Prosthetic design: Crowns that are overly contoured make it difficult to maintain proper hygiene [12]. Occlusal overload occurs when excessive forces lead to bone resorption [13].

### **Histopathological Perspective**

Peri-implant lesions show more plasma cell infiltration compared to periodontitis, which accounts for their quicker progression (2.5 times faster bone loss) [2].

### **Diagnostic Protocol.**

The clinical examination for peri-implantitis includes the use of plastic probes with a force of 0.25 N. The diagnostic criteria include detecting blood or pus while probing, probing depths of 6 mm or more, and movement, which implies a later stage of the illness [5]. The evaluation through radiographs involves standardized periapical images to measure bone loss, and cone-beam computed tomography (CBCT) is used to examine the three-dimensional shape of defects [14]. Advanced diagnostics feature MMP-8 point-of-care tests, providing 89% sensitivity in predicting active bone loss [15], alongside microbial PCR testing that reveals pathogen profiles for more precise antibiotic therapy [16]. It's important to remember that obtaining baseline radiographs when loading a prosthetic is crucial. If bone loss surpasses 0.2 mm per year from this initial point, it suggests the presence of a problem [17].

### **Non-Surgical Therapy**

For early peri-implantitis and mucositis with probing depths of 5 mm or less, first-line therapy is recommended. Jepsen and colleagues (2015) emphasize that managing mechanical plaque is still essential [18]. Key methods include erythritol air-polishing, which reduces biofilm by 67% at a 60° angle [19], using titanium curettes to remove calculus without harming implant surfaces, and using ultrasonics with PEEK-coated tips in conjunction with glycine irrigation. Adjunctive therapy includes local antiseptics using chlorhexidine chips, which prevent infections for 21 days [20] and systemic antibiotics, especially amoxicillin- metronidazole (500 mg TID for 7 days), for severe cases [21]. With a 2940 nm wavelength, the Er:YAG laser destroys 89% of biofilm [22]. Nonetheless, non-surgical treatment has its limitations, achieving resolution in only 37% of pockets exceeding 5 mm because of threads that are difficult to access [23].

### **Surgical Management**

Reconstructive surgery is recommended for horizontal defects [24] and involves techniques including osteoplasty to produce positive architecture, implantoplasty with diamond burs to smooth exposed threads, and an apically positioned flap. At three years, results indicate a 72% disease remission rate, despite the absence of bone fill [25]. During regenerative surgery, which follows the gold standard procedure [26], flap elevation and degranulation, surface decontamination with an Er:YAG laser, application of a xenograft (DBBM) combined with a collagen membrane, and primary closure are all steps that are taken. Results show that 81% of bone had filled in by the 24-month mark [27]. In a recent study, Roccuzzo et al. (2024) demonstrated that the combination of bone grafts and platelet-rich fibrin (PRF) not only accelerates the process of angiogenesis but also cuts the amount of time needed for healing by 35 percent [28].

### **Clinical Considerations and Maintenance**

One important consideration for choosing the right treatment is the morphology of the peri- implant defect. With a reported success rate of 81% [27], regenerative methods are most suited for treatments that involve abnormalities with three or four walls. A combination of regenerative procedures and guided bone regeneration (GBR) is effective in treating crater- shaped lesions, with a 68% success rate. Resective surgery is the most effective way to treat horizontal abnormalities, with a 72% success rate [25]. Decontamination of the implant surface is another essential component towards achieving excellent outcomes. Considered the gold standard due to its 98% bacterial kill rate, the Er:YAG laser is Chemical agents including 24% EDTA gel [30] can effectively remove endotoxin from the implant surface. Consequently, it is imperative to avoid damaging or changing the surface of the implant by not utilizing metal curettes during the cleaning procedure.

Supportive maintenance is essential in preventing the recurrence of peri-implantitis. Jepsen et al. (2015) emphasized that implementing a structured recall every three months can lead to a 58% reduction in recurrence rates [18]. During

maintenance visits, clinicians are required to evaluate probing depths (PD), bleeding on probing (BOP), and the mobility of implants.

Re-instrumentation generally involves the application of air-polishing in conjunction with titanium curettes. It is recommended that high-risk patients receive antimicrobial support, such as 0.12% chlorhexidine rinses. Annual periapical radiographs are recommended to assess bone levels and identify early changes. Long-term outcomes indicate that survival rates are significantly higher with supportive care, achieving 92.3% at five years with regular maintenance, in contrast to 64.7% without such care. [31]



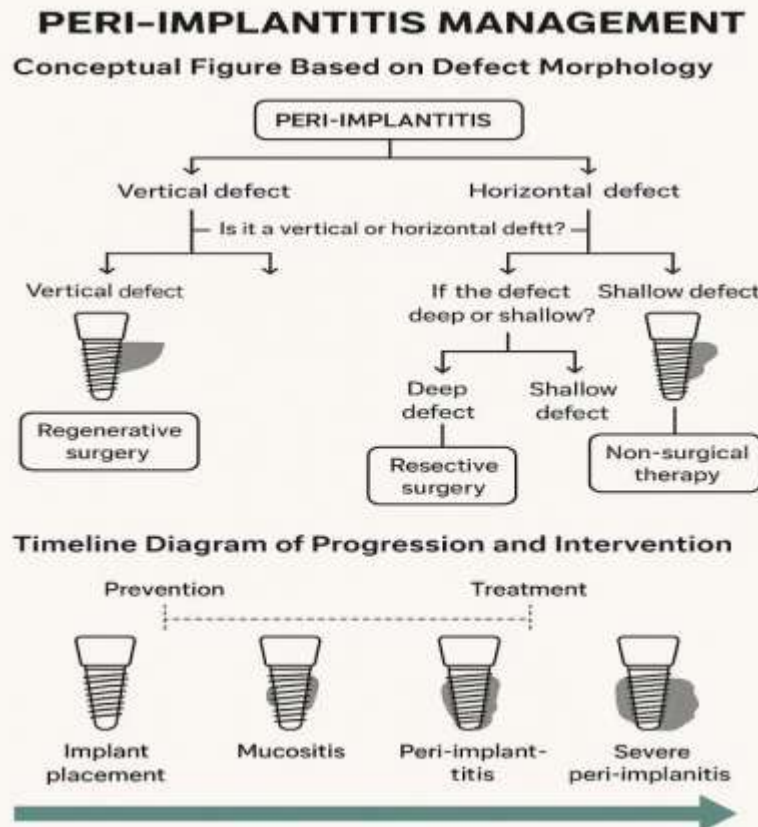

**Figure 1:-** Visual guide to peri-implantitis management. Top: Treatment decision tree based on defect morphology (vertical vs. horizontal, deep vs. shallow). Bottom: Timeline of peri-implantitis progression from implant placement to advanced bone loss, with corresponding intervention points. [5,18,26,28]Adapted by author based on data from Jepsen et al. (2015), Berglundh et al. (2018), Schwarz et al. (2010), and Roccuzzo et al. (2024).

### Emerging Innovations

New technologies are playing an important role in the management of peri-implantitis. Antibacterial coatings using zinc oxide nanoparticles show promise in reducing microbial adhesion on implant surfaces [32]. Photodynamic therapy, using methylene blue combined with 660 nm wavelength light, shows promise for the eradication of pathogenic microorganisms [33]. The diagnosis accuracy of peri-implant bone loss detection has been much enhanced by the use of artificial intelligence, most especially by convolutional networks. The stated general accuracy spans 61% to 94.74%. Early and accurate detection of peri-implant illness enabled by these artificial intelligence models helps doctors enhance the results and planning of treatment. [34].

### Clinical Protocol: The Cist Framework

From the clinical presentation, the Cumulative Interceptive Supportive Therapy (CIST) protocol, developed by Lang and Berglundh [35], is a structured, phase-oriented approach for the treatment of peri-implant disease. Throughout treatment, it allows for timely intervention at every level, ranging from the initial mucosal inflammation to the late stages of bone loss.

**Figure 2:- CIST Protocol.**

Stage	Clinical Presentation	Interventions	Key Reference
A	BOP+ without bone loss	Oral hygiene reinforcement	al. 2015 [18]
B	bone loss <2 mm	debridement + antiseptics	Smeets et al. 2014 [2]
C	bone loss 2– 4 mm	otics + occlusal adjustment	al. 2024 [28]
D	bone loss >4 mm	Resective/regenerative surgery	al. 2018 [5]

As an example, a diabetic patient who presents with a probing depth of 6 millimeters and a bone loss of 3 millimeters is considered to be in Stage C. Because of this particular circumstance, the intervention that would be most suitable would be mechanical debridement in conjunction with minocycline microspheres [36]. Later, if the problem doesn't go away, Stage D treatment would be done, which includes access flap surgery, decontamination with an Er:YAG laser, and the use of a xenograft with platelet-rich fibrin (PRF) [28].

### Conclusion:-

Peri-implantitis has a higher prevalence and clinical severity, thus it requires a systematic, evidence-based diagnosis, intervention, and maintenance. Early diagnosis with diagnostic tools such as MMP-8 testing and initial x-rays is essential to enable physicians to observe when the disease progresses in a timely way. Treatment should be led by defect morphology; non-surgical interventions are acceptable for early disease, while regenerative treatments are ideal for contained abnormalities. Structured maintenance, involving recalls every quarter, has been shown to decrease recurrence by 58% [18], underlining the importance of long-term follow-up.

Antibacterial coatings, photodynamic therapy, and artificial intelligence (AI)-aided diagnostics are some of the novel technologies that hold potential as augmentation of the fundamental concepts presented by Smeets et al. (2014) [2]; disease prevention by meticulous control of biofilm and improved prosthetic design remains the most critical aspect. In the future, additional research should concentrate on predictable and protocol re- osseointegration regimens as well as risk-based personalized approaches to improve clinical outcomes even further and implants to endure longer.

### References:-

1. Pjetursson BE, Thoma D, Jung R, Zwahlen M, Zembic A. A systematic review of the survival and complication rates of implant-supported fixed dental prostheses (FDP s) after a mean observation period of at least 5 years. *Clinical oral implants research*. 2012 Oct;23:22-38.
2. Smeets R, Henningsen A, Jung O, Heiland M, Hammächer C, Stein JM. Definition, etiology, prevention and treatment of peri-implantitis—a review. *Head & face medicine*. 2014 Dec;10:1-3.
3. Derks J, Tomasi C. Peri-implant health and disease. A systematic review of current epidemiology. *Journal of clinical periodontology*. 2015 Apr;42:S158-71.
4. Salvi GE, Cosgarea R, Sculean A. Prevalence and mechanisms of peri-implant diseases. *Journal of dental research*. 2017 Jan;96(1):31-7.
5. Berglundh T, Armitage G, Araujo MG, Avila-Ortiz G, Blanco J, Camargo PM, Chen S, Cochran D, Derks J, Figuero E, Hämmerle CH. Peri-implant diseases and conditions: Consensus report of workgroup 4 of the 2017 World Workshop on the Classification of Periodontal and Peri-Implant Diseases and Conditions. *Journal of clinical periodontology*. 2018 Jun;45:S286-91.
6. Thurnheer T, Belibasakis GN. Integration of non-oral bacteria into in vitro oral biofilms. *Virulence*. 2015 Apr 3;6(3):258-64.
7. Rams TE, Roberts TW, Feik D, MoIzan AK, Slots J. Clinical and microbiological findings on newly inserted hydroxyapatite-coated and pure-titanium human dental implants. *Clinical oral implants research*. 1991 Jul;2(3):121-7.
8. Jacobi-Gresser E, Huesker K, Schütt S. Genetic and immunological markers predict titanium implant failure: a retrospective study. *International journal of oral and maxillofacial surgery*. 2013 Apr 1;42(4):537-43.
9. Al Amri MD, Al-Johany SS, Al Baker AM, Al Rifaiy MQ, Abduljabbar TS, Al-Kheraif AA. Soft tissue changes and crestal bone loss around platform-switched implants placed at crestal and subcrestal levels: 36-month results from a prospective split-mouth clinical trial. *Clinical Oral Implants Research*. 2017 Nov;28(11):1342-7.
10. Heitz-Mayfield LJ, Mombelli A. The therapy of peri-implantitis: a systematic review. *International Journal of Oral & Maxillofacial Implants*. 2014 Jan 2;29.
11. Wilson Jr TG. The positive relationship between excess cement and peri-implant disease: a prospective clinical

- endoscopic study. *Journal of periodontology*. 2009 Sep;80(9):1388-92.
12. Linkevicius T, Puisys A, Steigmann M, Vindasiute E, Linkeviciene L. Influence of vertical soft tissue thickness on crestal bone changes around implants with platform switching: a comparative clinical study. *Clinical implant dentistry and related research*. 2015 Dec;17(6):1228-36.
  13. Naenni N, Schneider D, Jung RE, Hüsler J, Hämmerle CH, Thoma DS. Randomized clinical study assessing two membranes for guided bone regeneration of peri-implant bone defects: clinical and histological outcomes at 6 months. *Clinical Oral Implants Research*. 2017 Oct;28(10):1309-17.
  14. Temmerman A, Rasmusson L, Kübler A, Thor A, Quirynen M. An open, prospective, non-randomized, controlled, multicentre study to evaluate the clinical outcome of implant treatment in women over 60 years of age with osteoporosis/osteopenia: 1-year results. *Clinical oral implants research*. 2017 Jan;28(1):95-102.
  15. Sorsa T, Tervahartiala T, Leppilähti J, Hernandez M, Gamonal J, Tuomainen AM, Lauhio A, Pussinen PJ, Mäntylä P. Collagenase-2 (MMP-8) as a point-of-care biomarker in periodontitis and cardiovascular diseases. Therapeutic response to non-antimicrobial properties of tetracyclines. *Pharmacological Research*. 2011 Feb 1;63(2):108-13.
  16. Aghazadeh A, Rutger Persson G, Renvert S. A single-centre randomized controlled clinical trial on the adjunct treatment of intra-bony defects with autogenous bone or a xenograft: results after 12 months. *Journal of clinical periodontology*. 2012 Jul;39(7):666-73.
  17. Sculean A, Gruber R, Bosshardt DD. Soft tissue wound healing around teeth and dental implants. *Journal of clinical periodontology*. 2014 Apr 2;41.
  18. Jepsen S, Berglundh T, Genco R, Aass AM, Demirel K, Derks J, Figuero E, Giovannoli JL, Goldstein M, Lambert F, Ortiz-Vigon A. Primary prevention of peri-implantitis: Managing peri-implant mucositis. *Journal of clinical periodontology*. 2015 Apr;42:S152-7.
  19. Sahm N, Becker J, Santel T, Schwarz F. Non-surgical treatment of peri-implantitis using an air-abrasive device or mechanical debridement and local application of chlorhexidine: a prospective, randomized, controlled clinical study. *Journal of clinical periodontology*. 2011 Sep;38(9):872-8.
  20. Renvert S, Roos-Jansåker AM, Claffey N. Non-surgical treatment of peri-implant mucositis and peri-implantitis: a literature review. *Journal of clinical periodontology*. 2008 Sep;35:305-15.
  21. Mombelli A, Müller N, Cionca N. The epidemiology of peri-implantitis. *Clinical oral implants research*. 2012 Oct;23:67-76.
  22. Schwarz F, Bieling K, Bonsmann M, Latz T, Becker J. Nonsurgical treatment of moderate and advanced periimplantitis lesions: a controlled clinical study. *Clinical Oral Investigations*. 2006 Dec;10:279-88.
  23. Renvert S, Samuelsson E, Lindahl C, Persson GR. Mechanical non-surgical treatment of peri-implantitis: a double-blind randomized longitudinal clinical study. I: clinical results. *Journal of clinical periodontology*. 2009 Jul;36(7):604-9.
  24. Romeo E, Lops D, Chiapasco M, Ghisolfi M, Vogel G. Therapy of peri-implantitis with resective surgery. A 3-year clinical trial on rough screw-shaped oral implants. Part II: radiographic outcome. *Clinical oral implants research*. 2007 Apr;18(2):179-87.
  25. Serino G, Turri A. Outcome of surgical treatment of peri-implantitis: results from a 2-year prospective clinical study in humans. *Clinical oral implants research*. 2011 Nov;22(11):1214-20.
  26. Schwarz F, Sahm N, Schwarz K, Becker J. Impact of defect configuration on the clinical outcome following surgical regenerative therapy of peri-implantitis. *Journal of clinical periodontology*. 2010 May;37(5):449-55.
  27. Di Blasio L, Droetto S, Norman J, Bussolino F, Primo L. Protein Kinase D1 Regulates VEGF-A-Induced  $\alpha\beta 3$  Integrin Trafficking and Endothelial Cell Migration. *Traffic*. 2010 Aug;11(8):1107-18.
  28. Roccuzzo M, Mirra D, Roccuzzo A. Surgical treatment of peri-implantitis. *British dental journal*. 2024 May 24;236(10):803-8.
  29. Kreisler M, Kohnen W, Marinello C, Götz H, Duschner H, Jansen B, d'Hoedt B. Bactericidal effect of the Er: YAG laser on dental implant surfaces: an in vitro study. *Journal of periodontology*. 2002 Nov;73(11):1292-8.
  30. Tastepe CS, Liu Y, Visscher CM, Wismeijer D. Cleaning and modification of intraorally contaminated titanium discs with calcium phosphate powder abrasive treatment. *Clinical oral implants research*. 2013 Nov;24(11):1238-46.
  31. Monje A, Aranda L, Diaz KT, Alarcón MA, Bagramian RA, Wang HL, Catena A. Impact of maintenance therapy for the prevention of peri-implant diseases: a systematic review and meta-analysis. *Journal of dental research*. 2016 Apr;95(4):372-9.
  32. Abdulkareem EH, Memarzadeh K, Allaker RP, Huang J, Pratten J, Spratt D. Anti-biofilm activity of zinc oxide and hydroxyapatite nanoparticles as dental implant coating materials. *Journal of dentistry*. 2015 Dec 1;43(12):1462-9.

33. Bassetti M, Schär D, Wicki B, Eick S, Ramseier CA, Arweiler NB, Sculean A, Salvi GE. Anti-infective therapy of peri-implantitis with adjunctive local drug delivery or photodynamic therapy: 12-month outcomes of a randomized controlled clinical trial. *Clinical oral implants research*. 2014 Mar;25(3):279-87.
34. Mugri MH. Accuracy of Artificial Intelligence Models in Detecting Peri-Implant Bone Loss: A Systematic Review. *Diagnostics*. 2025 Mar 7;15(6):655.
35. Lang NP, Berglundh T, Working Group 4 of the Seventh European Workshop on Periodontology. Periimplant diseases: where are we now?—Consensus of the Seventh European Workshop on Periodontology. *Journal of clinical periodontology*. 2011 Mar;38:178-81.
36. Lu Y, Bao S, Luo H, Chen Q, Si M. Efficacy of adjunctive systemic or local antibiotic therapy in peri-implantitis: a systematic review and meta-analysis of randomized controlled clinical trials. *Journal of Zhejiang University-SCIENCE B*. 2024 Nov 7:1-3.